

## Bile Duct Brushings in a Jaundiced Woman

## Alfred J Garcia<sup>1</sup> and Jennifer M Smith<sup>2\*</sup>

<sup>1</sup>Fellow in Cytopathology, Los Angeles County and University of Southern California, Los Angeles, USA

<sup>2</sup>Department of Pathology, Keck School of Medicine, University of Southern California, Los Angeles, USA

\*Corresponding author: Jennifer Smith, Los Angeles County and University of Southern California, Med Ctr, Room CTA7A115, 1100 N. State Street, Los Angeles, CA 90033, USA, Tel: 323-409-1368; Fax: 323-441-8183; E-mail: smit338@usc.edu

Received date: Sep 26, 2015, Accepted date: Sep 29, 2015; Published date: Oct 01, 2015

**Copyright:** © 2015 Garcia AJ, et al. This is an open-access article distributed under the terms of the Creative Commons Attribution License, which permits unrestricted use, distribution, and reproduction in any medium, provided the original author and source are credited.

## Description

48 year old female with a history of choedocholithiasis who presented with recurrent abdominal pain and jaundice. Imaging/

ERCP revealed a high grade common bile duct stricture, choloenteric fistula, and an aberrantly placed stent. Bile duct brushings were performed on the high grade bile duct stricture (Figure 1).

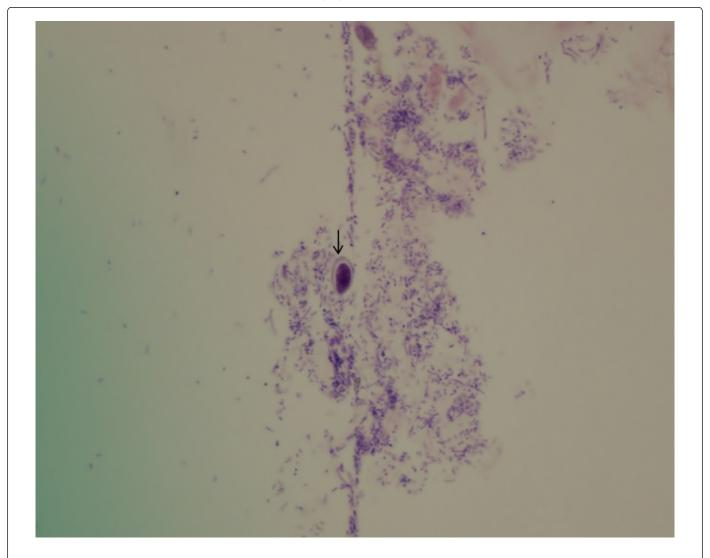

Figure 1: Bile duct brushings showed abundant bacteria and a parasitic egg with a shouldered operculum (arrow) and terminal knob, consistent with Clonorchis spp.