

Open Access

Hemolytic Uremic Syndrome Complicating Invasive *Streptococcus pneumoniae* Infections: Tunisian Experience

Hammi Yousra^{1*}, Sayari Taha¹, Chaffai Haifa¹, Borgi Aida², Jallouli Manel^{1,3}, Abidi Kamel^{1,3}, Bouziri Asma², Khaldi Ammar², Gorgi Yousr³, Ben Abdallah Taieb³, Ben Jaballah Najla² and Gargah Tahar^{1,3}

¹Department of Pediatric Nephrology, Charles Nicolle Hospital, Tunis, Tunisia

²Pediatric intensive care unit of Béchir Hamza Hospital, Tunis, Tunisia

³Laboratory of research immunology of Renal Transplantation and Immunopathology, Charles Nicolle Hospital, LR03SP01, Tunis El Manar University, Tunis, Tunisia

*Corresponding author: Hammi Yousra, Department of Pediatric Nephrology, Charles Nicolle Hospital, Boulevard 9 Avril, Bab Saadoun, Tunis-1007, Tunisia, Tel: +21697287367; E-mail: hammi_yousra@yahoo.fr

Received date: May 9, 2016; Accepted date: June 10, 2016; Published date: June 17, 2016

Copyright: © 2016 Yousra H, et al. This is an open-access article distributed under the terms of the Creative Commons Attribution License, which permits unrestricted use, distribution, and reproduction in any medium, provided the original author and source are credited.

Abstract

Hemolytic uremic syndrome (HUS), characterized by the triad of micro-angiopathic hemolytic anemia, thrombocytopenia, and acute renal insufficiency, is a common cause of acute renal failure in children. It usually follows an episode of gastroenteritis with enterotoxigenic *Escherichia coli* and is termed typical HUS. However, HUS is also a complication of invasive pneumococcal infection. Reasons for not diagnosing this condition include the absence of a specific laboratory test, the lack of consistent case definitions, unfamiliarity, a misdiagnosis of disseminated intravascular coagulation (DIC), and cases with micro-angiopathic hemolytic anemia and only mild renal injury.

The aim of our study is to describe the epidemiology, the treatment and the evolution of HUS after invasive pneumococcal infections in Tunisia. Cases were identified between 2008 and 2016. Infection with *S. pneumoniae* was confirmed with culture of cerebrospinal fluid, pleural fluid, or blood. Eight children fulfilled our criteria for inclusion in the study. Primary patterns were fever, respiratory signs, neurological signs and uncommon patterns. Pneumoniae was a presenting feature in 6 of 8 cases (75%), two patients had confirmed pneumococcal meningitis. Pneumococcal invasive infection was confirmed by positive yield for *S. pneumoniae* by culture in pleural levy or drainage in two cases, cerebrospinal fluid in two cases and blood in four cases. The mean duration of hospitalization was 23.5 days. Antibiotic therapy was initiated in all patients. Six patients from eight required dialysis for a median 27.8 days. No patients received plasma exchange therapy. Two patients died and. One patient with pneumococcal pneumatocele and presented a sepsis complicated with a nosocomial infection following a prolonged stay in the intensive care unit. One patient had bronchiectasis leading to recurrent broncho-pulmonary infections. One patient who was dialysis dependent at discharge died 4 months later.

Keywords: Infection; *S. pneumonia*; Hemolytic uremic syndrome; Renal failure; Dialysis

Introduction

Hemolytic uremic syndrome (HUS), characterized by the triad of micro-angiopathic hemolytic anemia, thrombocytopenia, and acute renal insufficiency, is a common cause of acute renal failure in children. It usually follows an episode of gastroenteritis with enterotoxigenic *Escherichia coli* and is termed typical HUS. However, HUS is also a complication of invasive pneumococcal infection. Early reports implied that this was a rare condition with a poor clinical outcome.

The incidence of HUS after invasive pneumococcal infections is as low but it is possible that pneumococcal HUS is underdiagnosed. Reasons for not diagnosing this condition include the absence of a specific laboratory test, the lack of consistent case definitions, unfamiliarity, a misdiagnosis of disseminated intravascular coagulation (DIC), and cases with micro-angiopathic hemolytic anemia and only mild renal injury. The aim of our study is to describe the epidemiology, the treatment and the evolution of HUS after invasive pneumococcal infections in Tunisia.

Material and Methods

Cases were defined as those presenting with micro-angiopathic hemolytic anemia (Hb less than 10 g/dl with fragmented RBCs), thrombocytopenia (platelet count less than 130×10^9 /l), and acute renal impairment with oliguria and elevated plasma creatinine for age associated with confirmed or suspected pneumococcal infection.

Cases were identified between 2008 and 2016. Infection with *S. pneumoniae* was confirmed with culture of cerebrospinal fluid, pleural fluid, or blood. Outcome data were collected and included hypertension (blood pressure 90 percentile for age and height), Proteinuria (quantitative proteinuria or urine dipstick analysis), and plasma creatinine level (umol/l) at the most recent clinic review.

Glomerular filtration rate (GFR) was calculated with the Schwartz Haycock formula. Disseminated intravenous coagulation was excluded. Complications resulting from pneumococcal infection were also identified. Citation: Yousra H, Taha S, Haifa C, Aida B, Manel J, et al. (2016) Hemolytic Uremic Syndrome Complicating Invasive Streptococcus pneumoniae Infections: Tunisian Experience. J Kidney 2: 129. doi:10.4172/2472-1220.1000129

Results

Patient

No. (P)

1

2

3 4

5

6 7

8

Age

Мо

Clinical presentation

Anti-Sp

vaccina-

tion

Eight children fulfilled our criteria for inclusion in the study. The median age at presentation was 16.6 months (range from 7 to 44 months). There were four boys and four girls (sex-ratio=1). Patients were all previously healthy and no one received anti-pneumococcal vaccination. Primary pattern was fever in 5 cases, respiratory signs in 5 cases, neurological signs in 2 cases and uncommon patterns (purpura, vomiting and abdominal pain). Median delay between primary signs onset and HUS was 8 days (range from four to twelve days)

Pneumonia was a presenting feature in 6 of 8 cases (75%), two patients had confirmed pneumococcal meningitis (Figure 1). T-antigen testing was not performed in all cases. However, in 7 cases pneumococcal infection was confirmed

Peak

SCr,

Umol/l

Gender

	10	No	Male	106	Yes	3	No	-	8	No	73	7 d	
													Γ
2	18	No	Male	132	Yes	20	No	-	42	No	39	40 d	
5	44	No	Female	103	Yes	13	No	-	26	No	37	14 d	
ł	24	No	Female	87	No	-	No	-	18	No	18	5 d	
													Γ
	11	No	Male	242	No	-	No	-		No			
			maic	<u></u>									ļ
;	8	No	Female	280	Yes		No	-		Yes	-	-	
													T

No

No

Duration

Dialysis,

Plasma

therapy

of

d

120

11

Dialysis

Table 1: Clinical presentation.

No

No

7

11

The median maximum creatinine level (pre-dialysis) was 207 umol/l (range 87-346 umol/l). The median minimum hemoglobin level was 5.23 g/dl (range, 2.8-7.2 g/dl). Median minimum platelet count was 43

Female

Male

360

346

Yes

Yes

109/l. Coombs test was positive in four cases and blood smear showed schizocytes in all cases ranging from 1.5 to 5% (Table 2).

-

12

Patient No.	Hb nadir	Transfusion	Platelets nadir	Coombs test result	Blood smear % schizocytes
1	2.8	2	14000	+ IgG / C3d	1.5

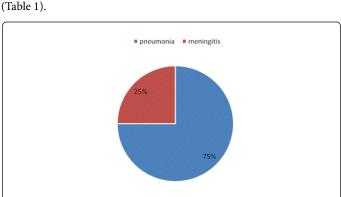

Discharge

Delay until

remission

Outcome 2mo, no CKD Baseline SCr 23 umol/I, Uprot =

1v.

Зу,

=0

NA 3y, pneumatocele, nosocomial infection, psychomotor retardation, baseline SCr 34

umol/l

4mo, no CKD baseline SCr38 umol/l .subdural hematoma

hemiparesia

peritonitis

SC

baseline SCr 24

umol/I Uprot = 0

bronchiectasis, baseline,

39 umol/l, Uprot

SCr,

Umol/l

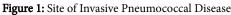

Death

Yes

No

Hospital

Duration,

d

Response

Page 3 of	5
-----------	---

2	6	1	15000	+ C3d	4
3	4.1	2	41000	Negative	5
4	6.2	1	75000	Negative	5
5	5.6	3	18000	Positive	yes
6	7.2	-	90000	Negative	yes
7	4	2	75000	Negative	yes
8	6	1	23000	Positive	yes

Table 2: Hematological signs.

Bacteriology

Pneumococcal invasive infection was confirmed by positive yield for *S. pneumoniae* by culture in pleural levy or drainage in two cases, cerebrospinal fluid in two cases and blood in four cases [Table 3]. All 7

isolates were fully susceptible to penicillin, cephalosporin, vancomycine and erythromycin. Serotype determination was not undertaken in all cases (Figure 2).

Patient No.	Primary patterns	Onset	Primary Infection	Positive Culture [*] Site (s)	Antibiotherapy	DIC	Classification
1	Dyspnea	7 d	Pneumonia	Pleural levy	Penicillin A	NA	Proven
2	Fever seizures	10 d	Meningitis	CSF	3GC+Vancomycine	no	Proven
3	Dyspnea	12 d	Pneumonia	NA	3GC+Vancomycine+clarid	no	Probable
4	Fever abdominal pain	NA	Pneumonia	Pleural drainage	3GC then Penicillin A	no	Proven
5	Vomiting dyspnea prupura	4 d	Pneumonia	Blood	3GC	no	Proven
6	Fever productive cough	7 d	Pneumonia	Blood	3GC+vancomycine	no	Proven
7	Fever irritability	12 d	Pneumonia	Blood	3GC+Vancomycine	no	Proven
8	Fever dyspnea	7 d	Meningitis	Blood / CSF	3GC+vancomycine	no	Proven

Table 3: Bacteriological data.

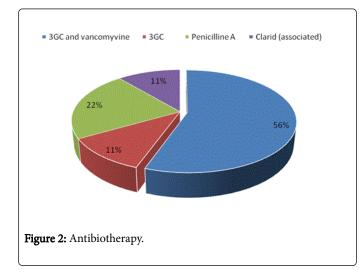

Treatment

The mean duration of hospitalization was 23.5 days. Antibiotic therapy was initiated in all patients. Five Patients were treated with the association Cefotaxime and vancomycine, one patient received only 3GC and two patient received penicillin A. Macrolids were associated once. Six patients from eight required dialysis for a median 27.8 days (range, 3-120 days).

No patients received plasma exchange therapy.

7 cases required transfusion at least once, four patients required two or more iterative transfusions. Of the patients who underwent transfusion, five of eight received leukocyte-depleted red blood cells. Whole blood transfusion was avoided in all patients.

None received platelets transfusion.

Renal biopsy was performed in one case. It showed thrombotic microangiopathy associated with extensive cortical necrosis (Masson's trichome stain).

Morbidity and mortality

Two patients died and. One patient with pneumococcal pneumatocele and presented a sepsis complicated with a nosocomial infection following a prolonged stay in the intensive care unit. One patient had bronchiectasis leading to recurrent broncho-pulmonary infections. One patient who was dialysis dependent at discharge died 4 months later.

Renal outcome

Mean discharge of serum creatinine median was 41 umol/l (range from 18 to 73 umol/l) and for patients whose evolution was favourable, median delay until remission was 15.6 days.

The median duration of follow-up was 18 months (range, 2-36 months). Estimated GFR was calculated for 5 patients. No patients had either hypertension or proteinuria on follow up and have chronic kidney disease on follow-up (Figure 3).

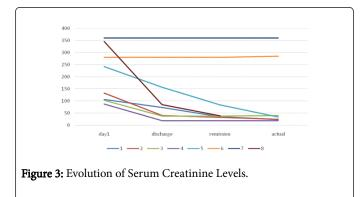

Neurologic outcome

One of the two patients with meningitis presented due to subdural hematoma during the acute phase of the illness, and leading to sequelar hemiparesia subsequently and the presented an ischemic cerebral stroke leading to transient focal neurological deficit. One patient presented a psychomotor retardation. Other patients had normal neurodevelopmental outcome.

Discussion

HUS complicating invasive pneumococcal infection was first described by Fischer and colleagues in 1971 [1]. Its incidence seems to increase in the last years reaching more than 5% of all HUS [2]. Reason of increasing prevalence is not clear. It affects mainly children under 2 years [3]. No gender predomination was reported [2,4]. In our study only one patient exceeded the age of 24 months. Delay between onset of pneumococcus-related symptoms and the development of HUS have been reported to range of one day to two weeks [5]. In our study it was eight days (range from four to twelve days).

Pneumonia is mostly the initial presentation [6] and meningitis is the second pattern. The diagnosis of HUS in our patients was made on the association of thrombocytopenia, micro-angiopathic anemia, renal insufficiency and blood smear showing schizocytes. Detection of red cell T-antigen activation was not performed in the patients because the tests were not available in Tunisia. Serotype determination was not undertaken in all cases. But concomitant IPD was confirmed in seven cases at least in one site. Treatment of *S. pneumonia* associated HUS is aimed at supportive care and treatment of underlying infection. Plasmapheresis has been advocated in the guideline. It is meant either to remove neuraminidase and anti-T antibodies or replacement of a deficient host factor [7]. This should be undertaken only in specialized pediatric nephrology centers. Plasma exchange was planned for all our patients but was undertaken in none in one study due to lack of resources. Generally reports indicated that *S. pneumonia* HUS is associated with a poor outcome [1]. In this rare condition patients are more likely to require dialysis (range 75% to 100). Dialysis is the appropriate issue to solve hyperuremia [8].

In the largest series (14 patients) from a single center collected in the pediatric nephrology department in Philadelphia between April 1988 and May 2009: Sixty-four percent of the patients recovered without any long-term sequelae. Three patients developed chronic kidney disease, 1 developed end-stage renal failure, and 1 died in the acute phase [4]. In our study, six patient required dialysis therapy for the management of acute renal failure and the duration was around 3 to 20 days. No one of our patients developed chronic kidney disease and all the survivors recovered totally without any sequelae.

In recent years, the morbidity and mortality rates have declined dramatically .it may be the result of advances in critical care management.

Mortality is higher (12%) than in the typical HUS, as it cumulates both prognosis of HUS and IPD. Other authors report an overall mortality rate of 13% in P-HUS comparing to 1.8% for typical HUS [9].

Death usually occurs during the acute illness and may be caused by complications of severe infection rather than to renal failure directly [10]. Our findings were different: Two patients died; the first presented a sepsis complicated with a nosocomial infection the second was dialysis dependent at discharge.

We reported a higher 25% overall mortality rate due to a reduced number, despite a comparative 7 day delay of management after onset. Literature report a higher mortality in the P-HUS patients due to meningitis subgroup reaching 88%, [11-13] in our series 100% of deaths occurred in patients with pneumonia.

Conclusions

Due to the impossibility of making precised diagnosis, the difficulty of reassembling the necessary criteria and certainly at the lack of specific paraclinical arguments. Authors continue to contribute to create consistent case definition by reassembling an amalgam of a series of an interweaving canon. Otherwise the introduction of the pneumococcal vaccine is surely benefic in reducing pneumococcal HUS among other IPD. We recommend the inclusion of the vaccine in future national immunization schedule as well as using expandedvalence vaccines to prevent this rare but potentially devastating complication.

References

 Fischer K, Poschmann A, Oster H (1971) Severe pneumonia with hemolysis caused by neuraminidase. Detection of cryptantigens by indirect immunofluorescent technic. Monatsschrift Für Kinderheilkd 119: 2-8.

Page 4 of 5

Citation: Yousra H, Taha S, Haifa C, Aida B, Manel J, et al. (2016) Hemolytic Uremic Syndrome Complicating Invasive *Streptococcus* pneumoniae Infections: Tunisian Experience. J Kidney 2: 129. doi:10.4172/2472-1220.1000129

Page 5 of 5

- Waters AM, Kerecuk L, Luk D, Haq MR, Fitzpatrick MM, et al. (2007) Hemolytic uremic syndrome associated with invasive pneumococcal disease: the United kingdom experience. J Pediatr 151: 140-144.
- Chautemps N, Milési C, Cambonie G, Duquesne F, Adra-Delenne AL, et al. (2008) Pneumococcal hemolytic uremic syndrome: about 2 cases. Arch Pediatr 15: 1206-1210.
- Copelovitch L, Kaplan BS (2010) Streptococcus pneumoniae- associated hemolytic uremic syndrome: classification and the emergence of serotype 19A. Pediatrics 125: e174-182.
- Gargah T, Cherif M, Goucha-Louzir R, Lakhoua MR (2012) Severe pneumococcal hemolytic uremic syndrome in an 8-month-old girl. Saudi J Kidney Dis Transpl 23: 1024-1027.
- 6. Loirat C, Frémeaux-Bacchi V (2011) Atypical hemolytic uremic syndrome. Orphanet J Rare Dis 6: 60.
- 7. Hopkins CK, Yuan S, Lu Q, Ziman A and Goldfinger D (2008) A severe case of atypical hemolytic uremic syndrome associated with pneumococcal infection and T activation treated successfully with plasma exchange. Transfusion 48: 2448-2452.

- Brandt J, Wong C, Mihm S, Roberts J, Smith J, et al. (2002) Invasive pneumococcal disease and hemolytic uremic syndrome. Pediatrics 110: 371-376.
- Campistol JM, Arias M, Ariceta G, Blasco M, Espinosa M, et al. (2013) An update for atypical hemolytic uraemic syndrome: diagnosis and treatment. A consensus document. Nefrol Publ Of Soc Esp Nefrol 33: 27-45.
- Tinsa F, Siala N, Ncibi N, Fetni I, Kasdalli K, et al. (2009) Pneumococcal infection and hemolytic uremic syndrome. La Tunisie medicale 87: 790-792.
- 11. Lee CS, Chen MJ, Chiou YH, Shen CF, Wu CY, et al. (2012) Invasive pneumococcal pneumonia is the major cause of paediatric hemolyticuraemic syndrome in Taiwan. Nephrol Carlton Vic 17: 48-52.
- Blasco Pelicano M, Rodríguez de Córdoba S2, Campistol Plana JM3 (2015) Atypical hemolytic uremic syndrome. Med Clin (Barc) 145: 438-445.
- Siegler RL (1995) The hemolytic uremic syndrome. Pediatr Clin North Am 42: 1505-1529.