

**Case Report** 

# Non-Operative Management of a Cervical Zygoapophyseal Joint Cyst: Case Report

## Christopher Thomas Plastaras, Todd Philip Beery\* and Akhil Madhukar Chhatre

Department of Physical Medicine and Rehabilitation, The University of Pennsylvania, Penn Spine Center Penn Medicine Rittenhouse, Philadelphia, USA

## Abstract

This report describes a case of an intraspinal extradural cyst arising from the C7-T1 zygapophyseal joint, resulting in spinal cord compression with the presentation of minimal pain and no pathologic neurologic findings. A 71-yearold male presents with a 4-month history moderate neck pain, radiating to the left shoulder. Physical examination revealed no motor or sensory deficits. Muscle stretch reflexes were intact in bilateral upper and lower extremities, and there was no imbalance with ambulation. Cervical MRI revealed a large cystic structure arising from the left C7-T1 zygapophyseal joint a causing compression of the spinal cord. He was managed conservatively with physical therapy given his level of pain and lack of neurological deficits and demonstrated improvement in his symptoms. Despite their rare occurrence, cervical intraspinal cysts causing cord compression can be considered a source of mild neck pain and can be managed conservatively in the absence of neurological symptoms.

Keywords: Neck pain; Cysts; Zygapophyseal joint; Spine

# Introduction

Cervical intraspinal extradural cysts are quite rare and are more common in the lumbar spine. When found in the cervical region, they typically arise at the C1-C2 junction or adjacent to the zygapophyseal joints at the C7- T1 level [1]. The pathogenesis of these cysts remains unclear and several mechanisms have been hypothesized to explain their development. These factors include degeneration, trauma, and inflammation [2-6]. The cysts usually cause pain and commonly cause radicluar or myelopathic symptoms secondary to the mass effect on adjacent neurologic structures. Surgical excision is often the treatment for symptomatic cervical cysts because of the presence of neurological involvement. We report an intraspinal extradural cyst arising from the C7-T1 zygoapophyseal joint, resulting in significant a spinal stenosis and spinal cord compression with the presentation of minimal pain and no pathologic neurologic findings.

# **Case Description**

71-year-old retired professor presented to a university based physiatric outpatient clinic with a 4-month history of moderate neck pain, which was rated a 4 on the numeric pain rating scale. The pain radiated to the superior lateral left shoulder, and was characterized as dull and achy. The symptoms started insidiously and there was no reported trauma, bowel or bladder changes, or imbalance.

Physical examination revealed no motor or sensory deficits. Muscle stretch reflexes were intact in bilateral upper and lower extremities. Spurling and Hoffmann's tests were negative bilaterally [7,8]. There was no imbalance with tandem walk. There was left paraspinal tenderness on palpation of the lower cervical spine [9,10].

Cervical radiographs displayed no instability with flexion and extension and multilevel degenerative disk and zygoapophyseal arthritis. Cervical MRI revealed a  $1.4 \times 1.5 \times 0.6$  cm large cystic structure arising from the left C7-T1 zygoapophyseal joint a causing moderate spinal canal stenosis with compression of the spinal cord. There was multi-level zygoapophyseal arthritis and minimal anterolisthesis of C4 over C5 and C7 over T1 (Figure 1).

He elected non-surgical conservative management given his mild pain and lack of neurological deficits. Symptoms were managed with a physical therapy program encompassed the principles of mechanical diagnosis and treatment. It also incorporated elements of postural re-training and education in proper ergonomics [11]. His symptoms improved over a six-week course of physical therapy and he elected no further treatment.

### Discussion

An intraspinal extradural cyst is a general term that encompasses synovial cysts, ganglion cysts, arachnoid cysts, and cysts originating from the intervertebral disc or ligamentum flavum. Another relevant term is juxtafacet cyst, which includes synovial and ganglion cysts arising adjacent to the zygoapophyseal joint [12]. Distinguishing between intraspinal ganglion and synovial cysts is difficult on the basis of imaging, and the distinction is made pathologically. Furthermore, there is no clear clinical significance in distinguishing between these two cysts since treatment and prognosis are identical [2]. In this case report, the specific cervical cyst cannot be definitively determined since surgical excision was not pursed and pathological examination was not possible.

Intraspinal extradural cysts occur rarely in the cervical spine

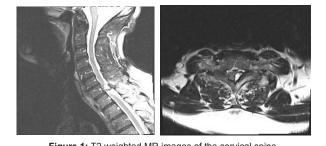

Figure 1: T2 weighted MR images of the cervical spine.

\*Corresponding author: Todd Philip Beery, DO, Department of Physical Medicine and Rehabilitation, The University of Pennsylvania, Penn Spine Center, Penn Medicine Rittenhouse, 1800 Lombard Street, 1st Floor Philadelphia, PA 19146, USA, Tel: 517-414-9009; E-mail: tbeery22@hotmail.com

Received March 18, 2013; Accepted May 06, 2013; Published May 08, 2013

Citation: Plastaras CT, Beery TP, Chhatre AM (2013) Non-Operative Management of a Cervical Zygoapophyseal Joint Cyst: Case Report. J Pain Relief 2: 116. doi:10.4172/2167-0846.1000116

**Copyright:** © 2013 Plastaras CT, et al. This is an open-access article distributed under the terms of the Creative Commons Attribution License, which permits unrestricted use, distribution, and reproduction in any medium, provided the original author and source are credited.

compared to the lumbar spine. There is a predilection to develop at the C1-C2 junction or C7-T1 level, with 63% of the reported cases occurring at these levels [1]. Twenty cases, including this one, were derived from the C7-T1 zygoapophyseal joint [13]. It is unclear why the majority of lower cervical cysts arise from this level, and not the C5-C6 level, where degenerative changes are most frequent. It is suggested that increased cyst occurrence at the C7-T1 is associated with it being immediately superior to the less mobile thoracic spine [14].

The exact etiology of intraspinal cysts remains unclear and several factors are thought to contribute to their development. These include degeneration, trauma, and inflammation. Associating pathology observed with occurrence of these cysts include intervertebral disc degeneration and spondylolisthesis [3]. It is proposed that excessive movement at the zygoapophyseal joint is involved with cyst formation [15]. Another hypothesis entails they are primarily related to degenerative changes within the joint [4,5]. It's the author's opinion that these two theories are not mutually exclusive, and both processes can occur concurrently and contribute to cyst formation. The case supports this stance with the patient having multilevel zygoapophyseal joint degeneration, in addition to anteriolisthesis at the level of the cyst.

Trauma is considered a cause for cyst development however in many cases the interval time between the incident and clinical onset was quite long, which casts doubt on the direct correlation [2,4,6]. Trauma can be associated with acute expansion of cysts. Two cases of paraplegia were reported after trauma in patients with cervical cysts [4,5]. Hemorrhage into the zygoapophyseal joints is uncommon, however it can lead to acute nerve compression [16,17]. In nontraumatic cases, such as the one reported here, the cysts are thought to develop slowly over time. We believe that this theory is consistent with the case, given the underwhelming signs and symptoms in the setting severe cord compression without myelomalacia. It is presumed that an acute process would present with more severe symptoms and neurological involvement.

The treatment for cervical intraspinal cysts in cases of irretractable pain and severe neurological involvement is surgical excision. In the cervical spine, surgical care typically consists of laminectomy and cyst excision. Cyst recurrence is not common with complete or even partial cyst excision [18]. Non-surgical management is a viable option and is often considered when pain is tolerable and no motor deficits are present. Conservative care consisting of physical therapy, analgesics, and anti-inflammatory medications should be considered in these instances. There are two reported cases of cervical intraspinal cyst resolution, confirmed on imaging, following conservative care [19,20]. In the case presented, a follow-up MRI was not performed however the authors are curious if any interval change in the cyst's size or perhaps cyst absorption occurred after physical therapy. Percutaneous aspiration of the cysts is another non-surgical option, which may provide temporary relief of symptoms, but must be weighed with the potential neurological complications of the procedure even with the assistance of advanced guided imaging. In general, it is not recommended unless there is an absolute contraindication to surgery [21]. In the case presented, the patient preferred conservative management with physical therapy and anti-inflammatory medication. This is a reasonable option given his lack of symptoms and normal neurologic examination. Proper education was given in respect to monitoring progressive symptoms, including weakness, imbalance, or bowel and bladder changes, which indicate neurologic compromise.

In conclusion, cervical intraspinal extradural cysts are rare, but when present they commonly occur at the C1-2 and C7-T1 levels. They typically present as a radiculopathy or myelopathy. This case

#### References

- Seo JY, Kee-Yong H (2012) Cervical intraspinal extradural ganglion cyst: a case report and review of literature. Eur J Orthop Surg Traumatol 22: 407-411.
- Sabo RA, Tracy PT, Weinger JM (1996) A series of 60 juxtafacet cysts: clinical presentation, the role of spinal instability, and treatment. J Neurosurg 85: 560-565.
- Amour TES (1994) Synovial cyst. In: Amour TES, Hodges S, Laakman RW, Tamas DE (Eds.), MRI of the spine. Raven Press, New York.
- Cartwright MJ, Nehls DG, Carrion CA, Spetzler RF (1985) Synovial cyst of a cervical facet joint: case report. Neurosurgery 16: 850-852.
- Jabre A, Shahbabian S, Keller JT (1987) Synovial cyst of the cervical spine. Neurosurgery 20: 316-318.
- Sypert GW, Leech RW, Harris AB (1973) Posttraumatic lumbar epidural true synovial cyst. Case report. J Neurosurg 39: 246-248.
- Tong HC, Haig AJ, Yamakawa K (2002) The Spurling test and cervical radiculopathy. Spine (Phila Pa 1976) 27: 156-159.
- Houten JK, Noce LA (2008) Clinical correlations of cervical myelopathy and the Hoffmann sign. J Neurosurg Spine 9: 237-242.
- Cohen SP, Bajwa ZH, Kraemer JJ, Dragovich A, Williams KA, et al. (2007) Factors predicting success and failure for cervical facet radiofrequency denervation: a multi-center analysis. Reg Anesth Pain Med 32: 495-503.
- Schneider GM, Jull G, Thomas K, Smith A, Emery C, et al. (2013) Intrarater and Interrater Reliability of Select Clinical Tests in Patients Referred for Diagnostic Facet Joint Blocks in the Cervical Spine. Arch Phys Med Rehabil.
- Clare HA, Adams R, Maher CG (2004) A systematic review of efficacy of McKenzie therapy for spinal pain. Aust J Physiother 50: 209-216.
- Kao CC, Winkler SS, Turner JH (1974) Synovial cyst of spinal facet. Case report. J Neurosurg 41: 372-376.
- Miwa M, Doita M, Takayama H, Muratsu H, Harada T, et al. (2004) An expanding cervical synovial cyst causing acute cervical radiculopathy. J Spinal Disord Tech 17: 331-333.
- Krauss WE, Atkinson JL, Miller GM (1998) Juxtafacet cysts of the cervical spine. Neurosurgery 43: 1363-1368.
- Holtzman RN, Dubin R, Yang WC, Rorat E, Liu HM, et al. (1987) Bilateral symptomatic intraspinal T12-L1 synovial cysts. Surg Neurol 28: 225-230.
- Banning CS, Thorell WE, Leibrock LG (2001) Patient outcome after resection of lumbar juxtafacet cysts. Spine (Phila Pa 1976) 26: 969-972.
- Xu R, Solakoglu C, Maleki Z, McGirt MJ, Gokaslan ZL, et al. (2011) Hemorrhagic synovial cyst: the possible role of initial trauma and subsequent microtrauma in its pathogenesis: case report. Neurosurgery 68: E858-865.
- Fonoff ET, Dias MP, Tarico MA (2004) Myelopathic presentation of cervical juxtafacet cyst: a case report. Spine (Phila Pa 1976) 29: E538-541.
- Cecchi PC, Peltz MT, Rizzo P, Musumeci A, Pinna G, et al. (2008) Conservative treatment of an atlantoaxial degenerative articular cyst: case report. Spine J 8: 687-690.
- Houten JK, Sanderson SP, Cooper PR (2003) Spontaneous regression of symptomatic lumbar synovial cysts. Report of three cases. J Neurosurg 99: 235-238.
- 21. Lunardi P, Acqui M, Ricci G, Agrillo A, Ferrante L (1999) Cervical synovial cysts: case report and review of the literature. Eur Spine J 8: 232-237.