García et al., J Community Med Health Educ 2017,

DOI: 10.4172/2161-0711.1000i101

Image Article OMICS International

## Thalamic Bilateral Lesions Due to Occlusion of the Artery of Percheron

Raquel Rodríguez García\*, Carmen Pascual, Lorena Forcelledo and Dolores Escudero

Servicio de Medicina Intensiva, Central University Hospital of Asturias, Oviedo, Spain

\*Corresponding author: García RR, Servicio de Medicina Intensiva, Central University Hospital of Asturias, Oviedo, Spain, Tel: 98510800; E-mail: rakel\_20r@hotmail.com

Received date: Sep 15, 2017; Accepted date: Sep 18, 2017; Published date: Sep 20, 2017

Copyright: © 2017 García RR, et al. This is an open-access article distributed under the terms of the Creative Commons Attribution License, which permits unrestricted use, distribution, and reproduction in any medium, provided the original author and source are credited.

Citation: García RR, Pascual C, Forcelledo L, Escudero D (2017) Thalamic Bilateral Lesions Due to Occlusion of the Artery of Percheron. J Community Med Health Educ 7: i101. doi:10.4172/2161-0711.1000i101

## Clinical Image

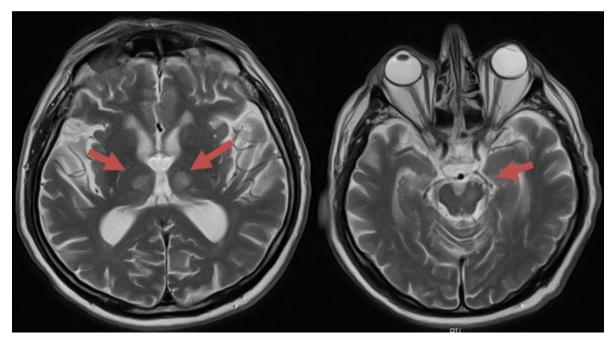

Figure 1: Brain MRI.

85-year-old man who was admitted to the ICU with a sudden deterioration in the level of consciousness. Once stabilized, a multimodal cranial CT was performed, without an image of ischemic pathology subsidiary of an endovascular treatment. After withdrawal of sedation, the patient presented a fluctuating state of consciousness, accompanied by palpebral ptosis and fluctuating right hemibody motor deficits too. Therefore, a new imaging study (brain MRI: Figure 1) was performed, confirming bilateral thalamic subacute ischemic

lesions in the territory of Percherón artery, with possible atherothrombotic etiology.

Percheron's syndrome or synchronous bilateral thalamic infarction is considered infrequent and difficult to diagnose due to its clinical variability. It is necessary to characterize it by magnetic resonance imaging (MRI).