

Analysis of Electroencephalogram Resting State in Diffuse Axonal Injury – A Pilot Study

Jéssica Natuline lanof^{1*}, Renato Teodoro Ramos², Luís Fernando Hindi Basile^{1,3}, Ricardo Nitrini¹ and Renato Anghinah¹

¹Neurology Department, Clinics Hospital of University of São Paulo School of Medicine (HCFMUSP), São Paulo, Brazil

²Psychiatry Institute - University of São Paulo, São Paulo, Brazil

³Laboratory of Psychophysiology - Methodist University of São Paulo, Brazil

*Corresponding author: Ianof, JN, Neurology Department, Clinics Hospital of University of São Paulo School of Medicine (HCFMUSP), Av. Dr. Enéas de Carvalho Aguiar, 255- Cerqueira César, Postal code: 05403-000, São Paulo, Brazil, Tel: + 55 11 96662-9321; E-mail: jessica.ianof@usp.br

Rec date: Mar 02, 2015; Acc date: Apr 14 2015; Pub date: Apr 20, 2015

Copyright: © 2015 lanof JN, et al. This is an open-access article distributed under the terms of the Creative Commons Attribution License, which permits unrestricted use, distribution, and reproduction in any medium, provided the original author and source are credited.

Abstract

Traumatic brain injury (TBI) is caused by an external mechanical force. The most common causes of TBI are car crash, falls, assaults and thefts and accidents during recreational activity. The acceleration-deceleration mechanism responsible for DAI, often damage the lateral and ventral regions of the frontal and temporal lobes. Deficits in attention and memory, difficulty in learning new information, solving problems and planning are common sequelae. Impulsivity and lack of self-control are also common after a TBI. Our goal was to correlate functional changes obtained in the electroencephalogram (EEG) with the cognitive decline in diffuse axonal injury (DAI) and understand the pathophysiology of this injury. Ten patients with diffuse axonal lesion and 5 control subjects were recruited by the Group of Cognitive Rehabilitation after TBI in the Division of Neurology, Clinics Hospital, Faculty of Medicine, University of São Paulo. A high-resolution EEG with 128 channels were performed at the Psychiatry Institute (LIM-23), University of São Paulo. The cortical sources of EEG rhythms were estimated by analysis of low resolution brain electromagnetic tomography (LORETA), which revealed that patients with DAI had reduced alpha activity and increased theta activity, indicating a slowing of brain activity. In contrast, control subjects showed a predominance of alpha activity and hippocampal activation during the exam, which was not observed in the group with DAI. The DAI patients showed reduced brain activity and little or no hippocampal activation, which is consistent with memory complaints presented by these patients.

Keywords: Electroencephalogram; Traumatic brain injury; Diffuse axonal injury; Low resolution brain electromagnetic tomography

Abbreviations

TBI: Traumatic Brain Injury; DAI: Diffuse Axonal Injury; EEG: Electroencephalogram;

CAP Pesq-Ethics in Research Committee of the Clinics Hospital of School of Medicine; University of São Paulo; LIM-23: Laboratory of Medical Investigation on Psychiatry Institute; LORETA: Low Resolution Brain Electromagnetic Tomography

Introduction

Traumatic brain injury (TBI) is a non-degenerative and noncongenital insult to the brain from an external mechanical force. It is associated with a diminished or altered state of consciousness and it can lead to permanent or temporary impairment of cognitive, physical, and psychosocial functions [1]. The most common causes of TBI are car crash, falls, assaults and thefts and accidents during recreational activity [2].

The acceleration-deceleration mechanism, responsible for diffuse axonal injury [DAI], causes the fast rotational forces that are attributed to shear strain, damaging the axons [3]. This mechanism often damages the lateral and ventral regions of the frontal and temporal lobes. Deficits in attention and memory, difficulty in learning new information, solving problems and planning are common sequelae. Impulsivity and lack of self-control are also common after a TBI [2]. The EEG immediately after TBI initially shows epileptiform activity [4], followed by suppressed cortical activity - which may last from seconds to about a minute [5]. Many patients return to normal within an hour, while others continue presenting focal or generalized slowing - which can last from weeks to a few months [6].

Although many neuroimaging techniques can show changes in the brain parenchyma following a DAI, there is a lot to learn about the relationship between the structural changes in the brain observed in a neuropathological examination and the objective evidence of dysfunctional electrophysiological changes measured with an electroencephalogram [EEG] [7]. EEG has been employed clinically as a measure of brain function [8]. Our interest is to know if the electrophysiological changes are persistence's years after a TBI.

Objective

Correlate functional changes obtained in the electroencephalogram (EEG) with the cognitive decline in diffuse axonal injury (DAI) and understand the pathophysiology of this injury.

Methods

Ethics statement

This study was approved by the Ethics in Research Committee (CAPPesq) of the Clinics Hospital of School of Medicine, University of São Paulo. All recruited participants provided written consent.

Participants

10 patients with diffuse axonal lesion and 5 control subjects were recruited by the Group of Cognitive Rehabilitation after TBI in the Division of Neurology, Clinics Hospital, Faculty of Medicine, University of São Paulo.

We diagnosed patients with DAI based on the following criteria [9]:

1) A loss of consciousness from the time of injury that persisted beyond 6 h;

2) No apparent hemorrhagic contusion on computed tomography (CT);

3) The presence of white matter injury on MRI.

Patients who participated in this study were examined in the chronic stage, during cognitive neurorehabilitation in our hospital. Three researchers selected the samples-2 neurosurgeons and 1 neurologist after evaluation by Neuroimage Service. The sample was not randomized. Most of our patients came into our group 2, 3 years after TBI with cognitive complaints (memory problems were one of the most common complaints). For that reason we decided to investigate if the electrophysiology of the hippocampus was affected in these patients.

Data acquisition

A high-resolution EEG with 128 channels were performed at the Laboratory of Medical Investigation on Psychiatry Institute (LIM-23), University of São Paulo. Placement of scalp electrodes (referential montage) followed the international 10–10 system [10].

These recordings were performed with digital equipment (Brain Vision). Sampling frequency was 10000 Hz. The impedance of all electrodes was maintained below 10 kO. Our recordings were performed at rest state. Subjects sat in a reclined chair for approximately 25 min. During this period the subjects kept their eyes closed most of the time (20 minutes). When drowsiness was noticed, they were asked to open their eyes.

An EEG technician and neurophysiologist were present during the entire recording session to observe the behavioral state of the patient and to monitor on-line for signal quality.

Analysis

The data from baseline EEG were processed off-line using the software of Brain Vision (Analyzer). The EEG was band pass filtered for 0,5-30 Hz. Samples were selected by visual inspection, by two independent neurophysiologists, in order to get epochs of 40 seconds (several 10- to 15-s periods edited to produce a single 40-s file) that were free of eye blinking, drowsiness, muscle movements, or equipment-related artifacts. The frequency domain analysis was performed using the Fast Fourier Transform and the cortical sources

of EEG rhythms were estimated by analysis of Low Resolution Brain Electromagnetic Tomography (LORETA).

Results

Demographic measures for the groups are reported in Table 1. Age ranged from 20 to 60 years (mean age: 38,6 years old) in the diffuse axonal injury group. Age ranged from 24 to 55 years old (mean age: 33,2 years old) in the control group.

	DAI			Control	
Case	Gender	Age (years)	Case	Gender	Age (years)
1	Male	53	1	Female	55
2	Male	39	2	Male	31
3	Female	20	3	Male	24
4	Male	60	4	Male	28
5	Male	60	5	Female	28
6	Female	20			
7	Female	20			
8	Female	48			
9	Male	32			
10	Female	34			

Table 1: Demographic characteristics of the groups

To illustrate the findings two sections of EEG traces were chosen one of a patient with DAI (Figure 1a) and one from a control subject (Figure 2a).

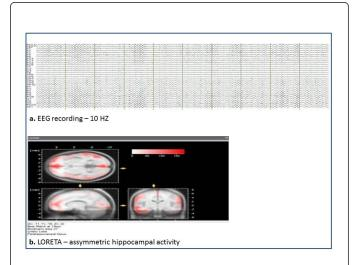

Figure 1: Case 1 - A 53-year-old man with a history of diffuse axonal injury – 10 HZ

Three patients in the DAI group had symmetric activity in LORETA and the other seven patients had an asymmetric activity

Page 3 of 4

DAI		Control	
Case	EEG	Case	EEG
1	10 Hz – AHA R	1	Low amplitude – SHA
2	Low amplitude –AHA L	2	10 Hz – SHA
3	9 Hz – AHA R	3	Low amplitude – SHA
4	8-9 Hz – AHA L	4	9 Hz - SHA
5	Low amplitude –AHA R	5	9 Hz - SHA
6	Low amplitude –AHA L		
7	9-10 Hz – SHA		
8	9 Hz – AHA L		
9	7-8 Hz – SHA		
10	Generalized lentification – SHA		

(Table 2). In contrast, all the subjects in the control group had symmetric activity in LORETA (Table 2).

Table 2: EEG of the groups. AHA – asymmetric hippocampal's activity; SHA – symmetric hipocampal's activity; R – right hippocampus shows less activity; L – left hippocampus shows less activity

Both traces showed symmetry and revealed a posterior 10 Hz activity. Analysis by LORETA of the chosen patient with DAI showed an asymmetry in the hippocampal activity - the right hippocampus has less activity than the left (Figure 1b). In the analysis of the chosen control subject, the LORETA showed that both hippocampi have a symmetric activity (Figure 2b).

EFF-1									
-				~					And and the
181			- interior	- marine		1 million	a la company	a standard and a stand of the	
Elle Contraction						1.000			
8				and the second			-		
	Takana a		-				a contraction		
SFA ANTINGANA									
ES									
				- 1000		1			
81			-		-	4	1	The second second	
P010									1111122
a. EEG re	cording –	10 HZ		00 100 110	200	-			
Lorwite]-	elo tèlo tèlo	250	-			
Longia	cording –		-	nia via via		-			

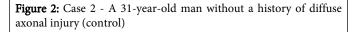

Discussion

The electrical activity is a relatively sensitive index of pathophysiological brain's response to immediate and secondary TBI. Thus, is closely related to the outcome of the patient's situation [11].

Quantitative EEG is a valuable method for evaluating brain function in healthy and also in diseased states [12]. But its use as a technique for mapping injured brain areas has not been sufficiently explored [13].

The ratio theta / alpha increases after a mild TBI and tends to return to normal within weeks to months [14]. The quantitative EEG also shows an immediate reduction in the mean frequency of alpha and increase in theta slow activity. These changes usually take weeks to months to resolve. The improvement is associated with reduction of symptoms [6]. We asked ourselves if these changes could also been seen in the chronic stage after a TBI.

LORETA analysis revealed that patients with DAI had reduced alpha activity and increased theta activity, indicating a slowing of brain activity. In contrast, control subjects showed a predominance of alpha activity and hippocampal activation during the exam, which was not observed in the group with DAI.

In conclusion, the DAI patients showed reduced brain activity and little or no hippocampal activation, which is consistent with memory complaints presented by these patients.

Future studies should include a larger sample group and a more detailed analysis of the data.

References

- 1. Jang SH (2009) Review of motor recovery in patients with traumatic brain injury. Neuro Rehabilitation 24: 349-353.
- Freire FR, Coelho F, Lacerda JR, Silva MF, Gonçalves VT, et al. (2011) Cognitive rehabilitation following traumatic brain injury. Dement. Neuropsychol 5:17-25.
- 3. Adams JH, Graham DI, Murray LS, Scott G (1982) Diffuse axonal injury due to non-missile head injury in humans: an analysis of 45 cases. Ann Neurol 12: 557-563.
- 4. Walker AE, Kollros JJ, Case TJ (1944) The physiological basis of concussion. J Neurosurg 1: 103–16.
- Shaw NA (2002) The neurophysiology of concussion. Prog Neurobiol 67: 281-344.
- Nuwer MR, Hovda DA, Schrader LM, Vespa PM (2005) Routine and quantitative EEG in mild traumatic brain injury. Clin Neurophysiol 116: 2001-2025.
- 7. Urakami Y (2012) Relationship between, sleep spindles and clinical recovery in patients with traumatic brain injury: a simultaneous EEG and MEG study. Clin EEG Neurosci 43: 39-47.
- 8. Neiman ES, Hanna PA (2009) EEG in Dementia and Encephalopathy. eMedicine from WebMD.
- Ezaki Y, Tsutsumi K, Morikawa M, Nagata I (2006) Role of diffusionweighted magnetic resonance imaging in diffuse axonal injury. Acta Radiol 47: 733-740.
- AES, American Electroencephalographic Society (Electrode Position Nomenclature Committee); Guideline Thirteen: Guidelines for Standard Electrode Position Nomenclature. J Clin Neurophysiol.
- 11. Bricolo A (1976) Electroencephalograhy in neurotraumatology. Clin Electroencephalogr 7: 184-197.
- Li Y, Liu XP, Ling XH2, Li JQ3, Yang WW2, et al. (2014) Mapping brain injury with symmetrical-channels' EEG signal analysis--a pilot study. Sci Rep 4: 5023.

- 13. Michel CM, Murray MM (2012) Towards the utilization of EEG as a brain imaging tool. Neuroimage 61: 371-385.
- 14. McCrea M, Prichep L, Powell MR, Chabot R, Barr WB (2010) Acute effects and recovery after sport-related concussion: a neurocognitive and

quantitative brain electrical activity study. J Head Trauma Rehabil 25: 283-292.