Clinical Image Open Access

# Bilateral Bronchiectasis in a 73 Year Old Man

#### Dipti Gothi\*

Department of Pulmonary Medicine, ESI, PGIMSR, New Delhi, India

## **Clinical Summary**

A 73yr old non-smoker man, retired school teacher, was referred for evaluation of breathlessness, cough with copious amount of sputum and intermittent fever of 2 years duration. There were no relevant systemic complaints or significant past history. On examination he had normal vital parameters and coarse crackles in the bilateral infrascapular and infra-axillary region.

The laboratory results showed normal haemogram and serum biochemistry. Enzyme linked immunosorbent assay for human immunodeficiency virus (HIV) was negative. The chest roentgenogram did not show any significant abnormality. He was subjected to high resolution computed tomography (HRCT) of thorax shown in Figure 1. The sputum smear examination for acid fast bacilli was positive.

## Diagnosis

- 1. What does HRCT thorax show? What are the differential diagnoses on HRCT thorax? What is the most likely diagnosis?
- 2. What is the classification of non tuberculous mycobacteria (NTM)?
- 3. What are the radiological manifestations pulmonary NTM?
- 4. What are tests required to confirm the diagnosis and what would be the final diagnosis if it is positive?

## **Answers**

- The HRCT thorax shows cystic lesions and nodular branching opacities prominently in the middle, lingular and lower lobes and a small cavity in the right lower lobe. The appearance of branching centrilobular nodules with bronchiectasis is highly suggestive of although not diagnostic of nodular bronchiectatic form of NTM [1]. It may also be seen in panbronchiolitis and bronchiectasis associated with non-specific bronchiolitis. If bronchiolitis with bronchiectasis is present in all the lobes or there is associated lobular consolidation or cavity, NTM pulmonary infection is the most likely diagnosis [1].
- 2. Runyon devised the first good scheme for grouping based on the growth rate and colony pigmentation [2]. Recently, a more appropriate grouping has been described based on the type of clinical disease they produce: disseminated disease, pulmonary disease, cutaneous disease, and others (eye, mastoid, sinus, breast, meninges, peritoneum, appendix, pericardium, kidney, prostate, bursa, joints, bones, lymph nodes) [3]. Disseminated disease usually occurs in immunocompromised host whereas localized disease i.e. pulmonary, cutaneous & others are reported in immunocompetent host [3].
- 3. The radiological manifestation of pulmonary NTM has three classic forms: nodular bronchiectasis, upper lobe cavity and hypersensitivity pneumonitis ("hot-tub lung") (Table 1) [4]. The nodular bronchiectatic form of pulmonary infection usually occurs in nonsmoker, middle-aged and elderly individuals without underlying lung disease. The typical HRCT findings

- of nodular bronchiectatic form of NTM are multiple small centrilobular nodules (<5 mm) with "tree in bud" appearance combined with bronchiectasis in the same lobe of the lung which progress over time [5]. The lesions are observed predominantly in the right middle lobe and lingular segment of the left upper lobe [4]. In contrast to nodular bronchiectatic form, the cavitary form is typically seen in smokers and elderly men with underlying chronic lung disease, usually chronic obstructive pulmonary disease. Though, radiologically the upper lobe cavitary form is similar to post primary pulmonary tuberculosis, clinically it has more indolent course. The pulmonary form of hypersensitivity pneumonitis (HP) is caused by hot tub exposure and is clinically and radiologically similar to HP due to other organisms [6].
- 4. As per the American Thoracic Society (ATS) guidelines it requires clinical features, radiological characteristics and positive cultures on two different occasions to diagnose NTM [7]. The patient had two positive BACTEC cultures and both showed positive Nitro Acetylamino hydroxyl propiophenone (NAP) test. Since the patient was a non-smoker without underlying lung disease with nodular bronchiectatic pattern on HRCT and two positive cultures he was diagnosed to have nodular bronchiectasis form of NTM. The nodular bronchiectatic form is treated only if the disease is progressive, thus he was kept under observation. In this case, since two sputum samples were sent for NTM culture soon after the patient presented, diagnosis was hastened.

## Discussion

NTM exist free in nature and are well recognized causes of disease in humans and animals. An assortment of names has been employed to describe these mycobacteria like: anonymous mycobacteria, tuberculoid mycobacteria, atypical mycobacteria, opportunistic mycobacteria and mycobacteria other than tuberculosis. NTM commonly causing pulmonary infection are Mycobacterium (M) avium-intercellulare complex (MAC); M. kansaii; M. abscessus; M. chelonae and M. fortuitum of which MAC is the commonest pathogen [5]. The nodular bronchiectatic form is usually caused by MAC, however M. abscessus, M. kansasii and M. fortuitum are also known to cause the disease [7]. The progression of disease in nodular form is slow and treatment is indicated only if the disease is progressive. The cavitary form of disease is generally caused by MAC, M. kansasii and to a lesser extent by M. xenopi, M. abscessus and M. malomense. It is progressive in nature, and if left untreated can lead to extensive lung destruction and death. HP is commonly associated with MAC. The prognosis is good and prompt

\*Corresponding author: Gothi D, Professor, Department of Pulmonary Medicine, Basaidarapur, Ring Road, ESI, PGIMSR, New Delhi, 110015, India, Tel: +919810080751; Fax: +919810080751; Email: diptigothi@gmail.com

Received July 30, 2016; Accepted August 10, 2016; Published August 13, 2016

Citation: Gothi D (2016) Bilateral Bronchiectasis in a 73 Year Old Man. J Clin Respir Dis Care 2: i003. doi: 10.4172/2472-1247.1000i003

Copyright: © 2016 Gothi D. This is an open-access article distributed under the terms of the Creative Commons Attribution License, which permits unrestricted use, distribution, and reproduction in any medium, provided the original author and source are credited

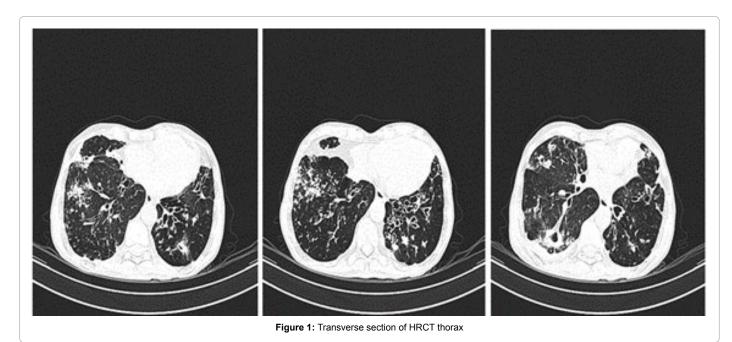

Cavitatory **Nodular bronchiectasis** Hypersensitivity pneumonitis Middle age Age Middle age/ elderly Any Predominantly male Predominently female Sex Any No underlying lung disease Underlying lung disease Chronic obstructive pulmonary disease No underlying disease Immunocompetency Immunocompetent Immunocompetent Immunocompetent Radiological pattern Upper lobe, Cavity, Nodule, similar to classical Middle/Lingular/lower lobe, bronchiectasis, III-defined, ground-glass centrilobular nodules, pulmonary Tuberculosis 'tree in bud' appearance more diffuse ground-glass opacities, and air trapping on expiratory examination Progression Slowly progressive Slowly progressive sometimes static Rapidly progressive MAC, M. kansasii and to a lesser extent by M. Mycobacterium (M) avium-intercellulare MAC Organism xenopi, M. abscessus and M. malomense complex (MAC), however M. abscessus, M. kansasii and M. fortuitum Indication of treatment Treatment is required Treatment is indicated only if the disease Prompt treatment is required Thrice in a week therapy Azithromycin/ Treatment Daily therapy Azithromycin/Clarithromycin, Cessation of exposure to hot water tubs,

Table 1: Clinicoradiological manifestations of Non Tuberculous Mycobacteria.

resolution of symptoms is expected following treatment [8]. Medical therapy for NTM involves multiple agents to facilitate clearance of organisms and minimize the emergence of drug resistance. Though it is important to identify the species for treatment the cornerstone agents include macrolides, ethambutol, and rifamycin. Patients with nodular bronchiectatic lung disease and those with less severe or indolent infections are effectively managed with a 3-times-weekly regimen that includes clarithromycin 1000 mg or azithromycin 500 mg plus ethambutol 25 mg/kg plus rifampin 10 mg/kg/day (maximum 600 mg/day) [7,9,10]. Intermittent drug therapy is not recommended for patients who have cavitary disease, patients who have been previously treated, or patients who have moderate or severe disease. The treatment is continued until culture is negative on therapy for 1 year. If the disease is progressive in spite of treatment and sufficiently localized and where lung function permits, surgical resection under chemotherapeutic cover is considered. In countries with high prevalence of tuberculosis, this entity needs to be remembered as it can lead to treatment failure [11]. To conclude, high index of suspicion is the key to the diagnosis of NTM infection. Patients with bronchiectasis and nodules on HRCT thorax should be advised a microbiological and culture examination of

Ethambutol, Rifampicin

their sputum for NTM organisms for early diagnosis and appropriate management [12].

corticosteroids, antimycobacterial therapy

#### References

Clarithromycin, Ethambutol, Rifampicin

- Koh WJ, Lee KS, Kwon OJ, Jeong YJ, Kwak SH, et al. (2005) Bilateral Bronchiectasis and Bronchiolitis at Thin-Section CT: Diagnostic Implications in Nontuberculous Mycobacterial Pulmonary Infection. Radiology 235: 282-288.
- Runyan EH (1959) Anonymous Mycobacteria in Pulmonary Disease. Med Clin North Am 43: 273-290.
- Saleeb P, Olivier KN (2010) Pulmonary nontuberculous mycobacterial disease: new insights into risk factors for susceptibility, epidemiology, and approaches to management in immunocompetent and immunocompromised patients. Curr Infect Dis Rep 12:198-203.
- Glassroth J (2008) Pulmonary Disease Due to Nontuberculous Mycobacteria. Chest 133: 243-251.
- Koh WJ, Kwon OJ, Lee KS (2002) Nontuberculous mycobacterial pulmonary diseases in immunocompetent patients. Korean J Radiol 3: 145-157.
- Marras TK, Wallace RJ, Koth LL, Stulbarg MS, Cowl CT, et al. (2005) Hypersensitivity pneumonitis reaction to Mycobacterium avium in household water. Chest127:664–671
- 7. American Thoracic Society Guidelines (2007) An Official ATS/IDSA Statement:

- Diagnosis, Treatment, and Prevention of Nontuberculous Mycobacterial Diseases. Am J Respir Crit Care Med 175: 367-416.
- Pham RV, Vydareny KH, Gal AA (2003) High-resolution computed tomography appearance of pulmonary Mycobacterium avium complex infection after exposure to hot tub: case of hot-tub lung. J Thorac Imaging 18: 48-52
- Koh WJ, Kwon OJ, Lee KS (2005) Diagnosis and treatment of nontuberculous mycobacterial pulmonary diseases: a Korean perspective. J Korean Med Sci 20: 913-925.
- Probst G, Apfel T, Schulz V, Petzoldt D, Wiebel M, et al. (1994) Diagnosis, therapy and prognosis of atypical mycobacterial infections--results of a retrospective study 48: 711-717.
- Dholakia YN, Shah DP (2015) Pulmonary Non-tuberculous Mycobacterial Infections in Category II Failures from National Tuberculosis Programme. Indian Journal of Chest Disease Allied Science. 57: 27-30.
- 12. O'Donnell AE (2008) Bronchiectasis. Chest 134: 815-823.