

Central Retinal Artery Occlusion with Patent Cilioretinal Artery

Nitin Kumar*

Medical Research Foundation, Uvea, 18 College Road, India

*Corresponding author: Nitin Kumar, Medical Research Foundation, Chennai, Tamil Nadu, India, Tel: 8056143969; E-mail: nitinkumarmeria@gmail.com

Received date: August 29, 2016; Accepted date: September 07, 2016; Published date: September 08, 2016

Copyright: © 2016 Kumar N, et al. This is an open-access article distributed under the terms of the Creative Commons Attribution License, which permits unrestricted use, distribution, and reproduction in any medium, provided the original author and source are credited.

Ophthalmic Image

This Ophthalmic Image describes a case of central retinal artery occlusion with patent cilioretinal artery in a woman in her 30s.



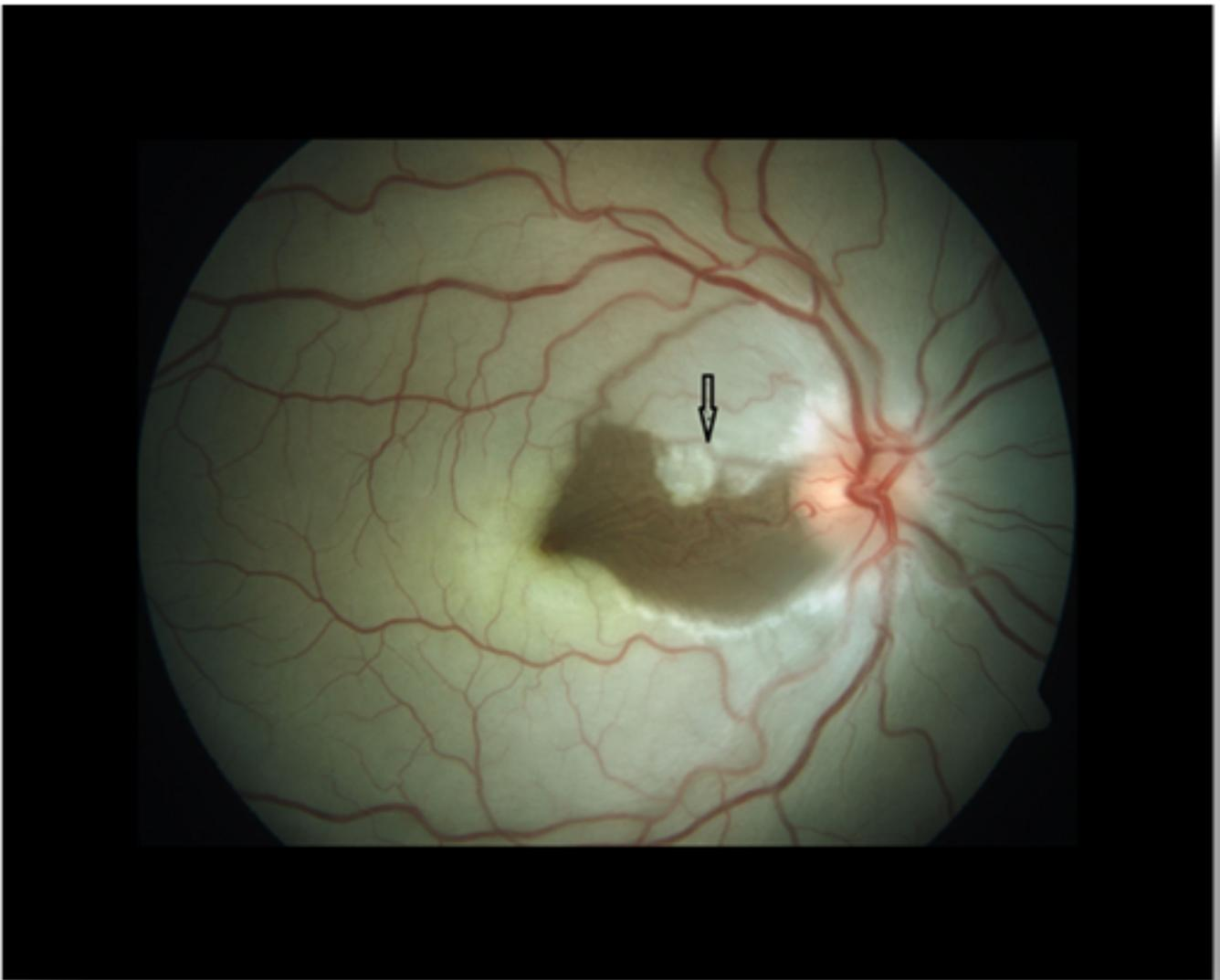

Figure 1: Fundus photograph of Right eye shows the presence of disc edema with mild hyperemia of the optic disc. Retina is edematous and opacified with loss of normal sheen, there is an area of normal retina at posterior pole with normal perfusion (arrowhead) corresponding to the circulation of cilioretinal artery.

A 35 year old female presented with sudden painless decrease of vision in her right eye. Visual acuity in her right eye was 6/12 on distant Snellen's acuity chart. A relative afferent pupillary defect was noted. Fundus examination in right eye showed optic disc swelling, retinal opacification and retinal edema with a perfused area of retina (Figure 1, arrowhead) at posterior pole suggestive of central retinal artery occlusion with patent cilioretinal artery. A detailed medical

history revealed that she had taken a dose of depot progesterone three months back for contraception. Complete haemogram, coagulation profile and lipid profile was normal. Carotid Doppler showed presence of a thrombus in right internal carotid artery for which she is under care of cardiologist. Central retinal artery occlusion with a patent cilioretinal artery presents with constriction of visual fields but central vision is preserved.