

Open Access

Challenge of Dealing with Acromegalic Patient with Non-Culprit Lesion

Manel Jemel*

Fattouma Bourguiba University Hospital, Monastir, Tunisia

Abstract

Acromegaly in commonly caused by GH secreting pituitary adenoma, which are a nearly always identifiable in conventional magnetic resonance (MRI). Rarely encountered, a patient with normal pituitary MRI, pose a diagnostic and therapeutic challenge. In this case a work up for ectopic acromegalic source of GH/GHRH should be considered. We herein report the case of a 60-year-old woman in whom we confirmed the GH excess. However, the imaging studies failed to identify the source of this pathology. Pituitary MRI failed to find an identifiable adenoma in MRI. The work up of ectopic GH/GHRH tumor was negative. In the lack of standard guidelines, our case is added to those reported in the literature to review the diagnostic challenge and management in such acromegalic patients.

Keywords: Acromegaly; MRI negative; Pituitary; Somatostatin analogs

Introduction

Acromegaly is a rare and slowly progressive disease caused by chronic hypersecretion of growth hormone (GH) and excess circulating insulin-like growth factor-1 (IGF-1). The subtle of the symptom induce a delay in the diagnosis. Its prevalence is estimated to 36-60 cases per million with an annual incidence of 3-4 per million [1]. This hormonal disorder is characterized typically skeletal changes with coarsened facial features, acral and soft tissue overgrowth, and a large variety of systemic manifestations, including cardiovascular, respiratory, gastrointestinal and metabolic systems. In the vast majority of cases, acromegalic patients harbor a growth hormone (GH) secreting pituitary adenoma, usually more than 1 cm, involving somatotroph cells [2]. For this reason, pituitary MRI is recommended as the first line imaging test to ascertain tumor size, location, and invasiveness [3].

Rarely, in less than 5% of cases, it is due to an excess of GHRH from a hypothalamic tumor or a neuroendocrine tumor (usually from lung or pancreas origin). More rarely an ectopic source of GH related to abdominal or hematopoietic tumor may be the etiology of acromegaly [4,5]. In some cases, the source of excess of GH became a challenge when the investigations failed to identify the etiology of acromegaly. There is a lack of a standard guidelines in management of such form of acromegaly with unidentifiable source of GH.

Case Report

A 60-year-old woman was referred to our hospital on clinical suspicion of acromegaly. She had a history of progressive change in facial appearance, with coarse facial features, and progressive enlargement of hands and feet. Acromegaly was confirmed by a lack of growth hormone level after 75 g glucose challenge test. by oral glucose tolerance test (OGTT) showing and elevated level of Insulin-like growth factor-1 (IGF-1). Other pituitary hormones are summarized in Table 1.

Pituitary MRI with was normal (Figures 1 and 2). Search for an ectopic tumor included chest, abdomen computed tomography didn't reveal any abnormality. Octreoscan did not show any ectopic uptake. Measurement of serum GHRH was normal: 0.78 ng/ml (0-10 ng/ml). In the absence of standard practice guidelines for the management of acromegaly with unidentifiable source of GH excess, we give the patient the option to undergo a surgical exploration of the pituitary gland, but she refused it. Our patient accepted medical treatment with Somatostatin receptor ligands (SRLs), as an alternative approach. Therefore, she was treated with somatostatin analogue. After one year of the treatment we achieve a biochemical remission with normal (IGF-1).

Biochemical tests	Results
Basal serum GH µg/L	4.74
GH nadir during OGTT µg/L	3.45
IGF-1: (117-329 μg/L)	548.6
TSH: (0.3-5.5 mIU/L)	0.72
FT4: (5,1-19,5 ng/l)	12.28
FSH: (1.5-12.4 mIU/L)	46.71
LH: (1.6-8.5 mIU/L)	15.86

Table 1: Hormonal analysis of patient.

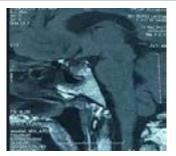

Figure 1: T1 weighted sagitatl MRI pre-contrast.

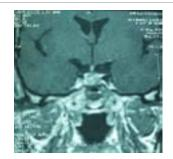

Figure 2: T1 weighted sagitatl MRI post-contrast.

*Corresponding author: Manel Jemel, Fattouma Bourguiba University Hospital, Monastir, Tunisia, Tel: +216 73 461 141; E-mail: maneljemel@gmail.com

Received September 28, 2017; Accepted November 22, 2017; Published November 27, 2017

Citation: Jemel M (2017) Challenge of Dealing with Acromegalic Patient with Non-Culprit Lesion. J Clin Case Rep 7: 1050. doi: 10.4172/2165-7920.10001050

Copyright: © 2017 Jemel M. This is an open-access article distributed under the terms of the Creative Commons Attribution License, which permits unrestricted use, distribution, and reproduction in any medium, provided the original author and source are credited.

Discussion

In view of the laboratory investigations that included measurement of serum insulin-like growth factor 1 (IGF1) and lack of suppression of GH to <1 μ g/l during OGTT test.

Once the biochemical diagnosis of acromegaly is made, current guidelines recommend contrast-enhanced pituitary MRI as the first line imaging modality [6].

Pituitary computed tomography should be performed If MRI is contraindicated or unavailable. At diagnosis, macroadenomas are detected in 73% of patients sometimes with extrasellar extension [1].

In rare case, acromegaly can be caused by GH secreting pituitary adenoma that are not evident on conventional MRI but discovered at surgical transsphenoidal pituitary exploration.

One of the previous reports discuss the value of selective samples from the inferior petrosal sinuses in acromegalic patients in whom imaging studies of the pituitary gland failed to indicate the presence of an adenoma. The study showed that samples from the inferior petrosal sinuses had more elevated levels of growth hormone than samples from a peripheral vein. It ranged from fivefold to 36-fold at the basic and 53-fold to 74fold in response to GHRH stimulation. In all patients surgical pituitary exploration concluded to GH microadenoma. However, the cut-off of criteria for central to peripheral ratios are not well established [7].

With the advances in imaging exploration of the pituitary, Daud et al. report the case of an acromegalic patient in whom the MRI with and without contrast, including thin-cut spoiled-gradient recalled (SPGR) imaging failed to show any pituitary adenoma. Surgical pituitary adenoma discovered a 9-mm adenoma which was resected. The biochemical remission was obtained in the follow up [8].

In a retrospective review at two tertiary care centers, the frequency of tumors in 190 acromegalic patients with negative MRI imaging was 3.2% (3 male patients and 3 female patients).

For tumor localization, similar to the SPGR technique, the contrast-enhanced volumetric interpolated breath-hold examination MRI sequence (1.2 mm of thickness) VIBE MRI imaging, can provide superior soft tissue sensitivity. This later was used in three patients in whom the conventional T1-weighted imaging didn't provided evidence of an adenoma. As a result, in one of these three patients VIBE MRI imaging detected a 4 mm microadenoma that was confirmed to be GH-secreting one at surgery and histological analysis. In the other five cases in this study a pituitary adenoma was identified and removed at transsphenoidal pituitary surgery (mean diameter: 5,6 mm; range 5-6,7 mm). The biochemical remission was achieved in all patients after surgical resection [9]. In our case, the conventional MRI did not show any pituitary mass. In the lack of VIBE MRI in our country, the work up for ectopic source of excess of GH didn't conclude to any tumor. Currently there is no consensus for the management of a patient with unidentifiable source of acromegaly. In most of the previous reports, the surgical exploration of the pituitary identified a microadenoma. The subsequent resection of the lesion and histopathologic examination confirmed the somatotrope nature biochemical remission was excellent in all the cases. The surgical treatment of GH adenoma is is considered the first line therapy in almost all patients with GH adenoma. The success and long-term remission depend on surgeon experience and can reached the rate of more than 85% in microadenoma and 40% to 50% for macroadenomas [10,11].

Radiation therapy (either fractionated or stereotactic radiosurgery) for

GH-secreting pituitary adenomas is mainly used for: after non-curative surgery and poor response or inaccessibility to medical treatment. Furthermore, the effectiveness of radiation therapy in normalizing GH levels occurs over years, and adjuvant medical therapy is necessary to maintain biochemical control during that period of time [12].

Page 2 of 2

For these reasons, surgery is considered the initial therapy of choice in almost all patients.

In our case our patient refuse the surgery therefore medical was an alternative option treatment so we prescribed a soatostatin analogues. After one year of follow-up we reached a biochemical remission. However she should be contrained to a long term medical therapy.

Conclusion

We have added our case report to expose the challenge in the management of acromegaly in rare cases when no remarkable pituitary imaging and no evidence of ectopic GH/GHRH production. The transphenoidal pituitary surgery is considered effective in most patients to identify and subsequently resect microadenoma with successful remission. Long term treatment with Somatostatin receptor ligands (SRLs) can be an alternative approach if the reimbursement for specific drugs is possible.

References

- Mestron A, Webb SM, Astorga R, Benito P, Catala M, et al. (2004) Epidemiology, clinical characteristics, outcome, morbidity and mortality in acromegaly based on the Spanish Acromegaly Registry (Registro Espanol de Acromegalia, REA). Eur J Endocrinol 151: 439-446.
- Melmed S (2009) Acromegaly pathogenesis and treatment. J Clin Invest 119: 3189-3202.
- Famini P, Maya MM, Melmed S (2011) Pituitary magnetic resonance imaging for sellar and parasellar masses: Ten-year experience in 2598 patients. J Clin Endocrinol Metab 96: 1633-1641.
- Ghazi AA, Amirbaigloo A, Dezfooli AA, Saadat N, Ghazi S, et al. (2013) Ectopic acromegaly due to growth hormone releasing hormone. Endocrine 43: 293-302.
- Melmed S, Ezrin C, Kovacs K, Goodman RS, Frohman LA (1985) Acromegaly due to secretion of growth hormone by an ectopic pancreatic islet-cell tumor. N Engl J Med 312: 9-17
- Abu Dabrh AM, Mohammed K, Asi N, Farah WH, Wang Z, et al. (2014) Surgical interventions and medical treatments in treatment-naive patients with acromegaly: systematic review and meta-analysis. J Clinical Endocrinol Metab99: 4003-4014.
- Doppman JL, Miller DL, Patronas NJ, Oldfield EH, Merriam GR, et al. (1990) The diagnosis of acromegaly: Value of inferior petrosal sinus sampling. Am J Roentgenol 154: 1075-1077.
- Daud S, Hamrahian AH, Weil RJ, Hamaty M, Prayson RA, et al. (2009) Acromegaly with negative pituitary MRI and no evidence of ectopic source: The role of transphenoidal pituitary exploration? Pituitary 14: 414-417.
- Russell RL, Bogdan AK, Gautam UM, John AJ, Edward HO (2010) Acromegaly without imaging evidence of pituitary adenoma. J Clin Endocrinol Metab 95: 4192-4196.
- Jane JA, Starke RM, Elzoghby MA, Reames DL, Payne SC, et al. (2011) Endoscopic transsphenoidal surgery for acromegaly: Remission using modern criteria, complications, and predictors of outcome. J Clin Endocrinol Metab 96: 2732-2740.
- Starke RM, Raper DM, Payne SC, VanceML, Oldfield EH, et al. (2013) Endoscopic vs microsurgical transsphenoidal surgery for acromegaly: Outcomes in a concurrent series of patients using modern criteria for remission. J Clin Endocrinol Metab 98: 3190-3198.
- Jallad RS, Musolino NR, Salgado LR, Bronstein MD (2007) Treatment of acromegaly: Is there still a place for radiotherapy? Pituitary 10: 53-59.