

Mini Review

First Report of Familial Juvenile Hyperuricemic Nephropathy (FJHN) in Iran Caused By a Novel *De Novo* Mutation (E197X) in *UMOD*

Tahereh Malakoutian¹, Atefeh Amouzegar¹, Farzaneh Vali², Mojgan Asgari¹ and Babak Behnam^{2,3}

¹Hasheminejad Kidney Center, Hospital Management Research Center, Iran University of Medical Sciences, Tehran, Iran

²Department of Medical Genetics and Molecular Biology, Faculty of Medicine, Iran University of Medical Sciences (IUMS), Tehran, Iran

³NIH Undiagnosed Diseases Program, Office of the Clinical Director, National Human Genome Research Institute (NHGRI), National Institute of Health (NIH), Bethesda, MD 20892, USA

*Corresponding author: Babak Behnam, NIH Undiagnosed Diseases Program, Office of the Clinical Director, National Human Genome Research Institute (NHGRI), National Institute of Health (NIH), Bethesda, MD 20892, USA, Tel: 3015945182; Fax: 3014800804; E-mail: b_behnam@yahoo.com

Received date: May 12, 2016; Accepted date: May 24, 2016; Published date: May 29, 2016

Copyright: © 2016 Malakoutian T, et al. This is an open-access article distributed under the terms of the Creative Commons Attribution License, which permits unrestricted use, distribution, and reproduction in any medium, provided the original author and source are credited.

Abstract

Uromodulin (*UMOD*) gene mutation causes autosomal dominant Uromodulin-Associated Kidney Disease (UAKD), which in turn leads to end-stage renal disease. This is the first case report of a family with UAKD caused by a novel *de novo* mutation (E197X) in the *UMOD* gene. This case is a 28-year-old man with severely reduced kidney function [1]. No similar case was reported in his family history. This report highlights and reminds the importance of genetic screening in young patients involving kidney dysfunction, as the UAKD and some other kidney genetic diseases may be late-onset.

Keywords: Juvenile hyperuricemic nephropathy; Mutation; Genetic screening; Kidney dysfunction

hyperuricemia, renal failure and positive family history of gout and end stage renal disease.

Introduction

Familial Juvenile Hyperuricemic Nephropathy (FJHN) is a rare autosomal dominant disease characterized by hyperuricemia, gout and chronic renal disease [1-4], that can affect both gender, equally, at young age. Hyperuricemia results from reduced fractional excretion of urate due to a defect in its transport in the proximal tubule [5]. Renal impairment usually appears during the teenage years and slowly progress to 30s and leads to end stage renal failure within 10 to 20 years [6]. Renal ultrasound appearances have been reported showing reduced renal size with abnormal echogenicity and occasionally renal cysts in some kindred [7-9].

Histologic examination demonstrates chronic interstitial nephritis. The most remarkable feature is thickening and splitting of tubular basement membrane [10].

FJHN is caused by mutations in uromodulin gene (*UMOD*) that encodes uromodulin protein as a specific urate transporter channel and has been mapped on chromosome 16p11-p13 (16p11.2) [2]. *UMOD* function is not completely clear, although it is the most observed protein in the urine of healthy people. It may protect against urinary tract infections and help control the secretion of water in urine.

Mutations of the gene encoding uromodulin (*UMOD*) have been reported in several studies [1]. Most mutations in the *UMOD* change a single amino acid and alter the structure of the protein resulting in no release from kidney cells. Abnormal uromodulin may also trigger apoptosis of kidney cells and cause progressive kidney disease.

Untill now about 50 families have been reported in literature. This is the first case report from Iran that is related to a young male with

UMOD Gene Analysis

Genomic DNA was extracted from peripheral leukocytes using standard method (Table 1). The coding region of the *UMOD* gene and its intron-exon boundaries were amplified via PCR. The primers are listed (Table 2), and PCR conditions are available upon request. Single-strand sequencing was performed utilizing standard methods and gene specific primers via ABI 3730 (Applied Biosystems, Macrogen, South Korea). Sequences of all amplicons were compared with the published template (accession no. NM_003361.3) using Mutation Surveyor (version 3.20; Soft Genetics, State College, PA). Any changes in the sequence were checked against published polymorphisms and mutations and for conservation across species.

Lab test	Value
FBS	101 mg/dl
BUN	106 mg/dl
Cr	8.5 mg/dl
Uric acid	13.4 mg/dl
Calcium	9.7 mg/dl
Phosphorus	8.2

Table 1: Laboratory tests of the patient involved in FJHN.

Case Report

A 28 years old male, the first kid/sib of healthy parents with consanguineous marriage admitted to Hasheminejad hospital with hypertension, lower extremities edema, and high serum creatinine

level. Past medical history was remarkable for hyperuricemia and gout. On admission the blood pressure was 160/90 and pitting edema of both lower limbs was found, other organs were otherwise normal. On sonographic examination right kidney was 114 mm and contained a thick wall cyst measured 23×24 mm and left kidney was 90 mm, with increased cortical echogenicity in the cortex of both kidneys. Doppler sonographic findings were RI=0.65 in right and 0.7 in left kidney.

UMOD-1F	CTCTTGCTGTTAGAAGGTGCGA	574 bp	
UMOD-1R	GCAAGTTGTTCATTGTTGTAACCC		
UMOD -2F	GGTGAGTCCAGAACACTATTCCA	721 bp	
UMOD -2R	ATTCAGCATCTCAGGTCCTACTG		
UMOD -3Fa	CTTGACATCATCAGAGGAGTTTTG		
UMOD -3Ra	ACTCACAGTGCCATCCATCC	— 530 bp	
UMOD -3Fb	CTGCACAGACGTGGATGAGT		
UMOD -3Rb	CTCACCAGTGATGTTGAAGTCC	769 bp	
UMOD -4F	CGGCTACTACGTCTACAACCTGAC		
UMOD -4R	TGCCGGCTTTAATGGGTATTAG	436 bp	
UMOD -5F	GGTATATAACCCACATTTAGGGGAAC		
UMOD -5R	CCTACTATGGCCCTACTTTTCCC	— 761 bp	
UMOD -6F	CAGACATGAGACCAGCAGATTTAG		
UMOD -6R	AGCCAGGCTTAATAACTCACTCAA	540 bp	
UMOD -7F	CAAGTTGACCTGCGTGTACTTATT	050 h	
UMOD -7R	AATGCTAAGGTTCAGCTAAAGGG	—— 853 bp	
UMOD -8F	CTATGGCATGCTACACACAGTTC	507.6	
UMOD -8R	ATCCCACCTGATTTCCCCT	587 bp	
UMOD -9F	GGTATTACTGGTTCCCTTTCCTCA	550 h .	
UMOD -9R	CCGTGTCCTGTGTTACATTCATC	558 bp	
UMOD -10F	AGGGTTGGGACCTTTCTCC	440.5	
UMOD -10R	GAGAGATGCATGATCTCAGTAGGAC	— 412 bp	
UMOD -11F	TCGGTCCACCTTTTTCAGG	440	
UMOD -11R	CAGGTACACCGTCACAAGTCC	442 bp	

 Table 2: List of UDO-specific primers.

In the family history, his father and mother were cousins, his elder brother was diagnosed with gout and renal failure at age 33, and other positive findings were hyperuricemia and renal stone in his two cousins. Laboratory examination was as follow:

Due to renal failure and normal kidney size, a renal biopsy was done, which revealed advanced glomerulosclerosis in focal and segmental pattern, severe tubular atrophy and proportional fibrosis mostly secondary and mild to moderate arterionephrosclerosis (Figure 1).

We proposed Familial juvenile hyperuricemic nephropathy as the most possible diagnosis for this patient with respect to clinical

manifestations, paraclinical findings, and family history, which led us to perform genetic study to confirm the diagnosis. Sequencing analysis showed that the patient is homozygous for a novel nonsense mutation, c.589G>T; p.E197X, in exon 3 of the *UMOD* gene (Figure 2). This confirms and interprets his involvement in familial juvenile hyperuricemic nephropathy.

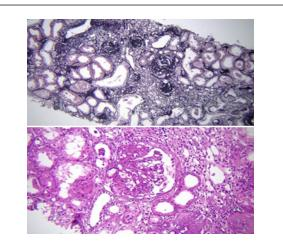

Figure 1: Top panel: Globally sclerosed glomeruli associated with atrophic tubules and chronic inflammatory cells infiltration of interstitium (x10 silver stain). Bottom panel: Segmentally large glomerulus and chronically inflamed interstitium associated with atrophic tubules (x20 H&E).

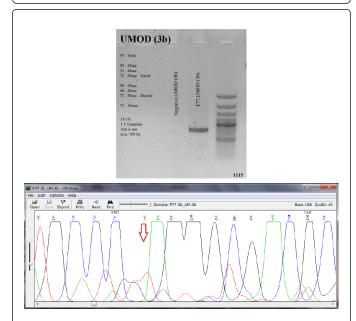

Figure 2: Amplification and Sequence Analysis of *UMOD* exon 3. Top: Genomic PCR amplifies the exon 3 using the gene-specific pair of primers (3b). Bottom: Corresponding chromatogram (Chromas software version 2.4.1) for the region containing alterations. Red arrow shows the substituted nucleotide.

Page 2 of 4

Discussion

Familial juvenile hyperuricemic nephropathy (FJHN) is a rare autosomal-dominant disorder characterized by hyperuricemia and decreased urinary excretion of urate, chronic interstitial nephritis, and result in progressive renal failure [11,12]. The basic mechanism of the correlation between early hyperuricemia and subsequent progressive renal involvement is unclear. FJHN and autosomal-dominant Medullary cystic kidney disease (MCKD) overlap in some clinical features and manifestations. MCDK is also a rare disease with progressive chronic interstitial nephritis during adulthood, associated with an inconstant observation of corticomedullary cysts [13-16].

	Variation/Location	Clinical significance (Last reviewed)
1	27-BP DEL, NT1966	Pathogenic (Dec 1, 2002)
2	c.943T>C (p.Cys315Arg)	Pathogenic (Dec 15, 2003)
3	c.898T>G (p.Cys300Gly)	Pathogenic (Mar 1, 2003)
4	c.817G>T (p.Val273Phe)	Pathogenic (Sep 1, 2006)
5	c.764G>A (p.Cys255Tyr)	Pathogenic (Mar 1, 2003)
6	c.743G>C (p.Cys248Ser)	Pathogenic (May 15, 2010)
7	c.649T>G (p.Cys217Gly)	Pathogenic (Jan 6, 2012)
8	c.649T>C (p.Cys217Arg)	Pathogenic (Dec 17, 2004)
9	c.443G>A (p.Cys148Tyr)	Pathogenic (Dec 1, 2002)
10	c.383A>G (p.Asn128Ser)	Pathogenic (Mar 1, 2003)
11	c.376T>C (p.Cys126Arg)	Pathogenic (Jan 6, 2012)
12	c.307G>T (p.Gly103Cys)	Pathogenic (Dec 1, 2002)
13	c.230G>A (p.Cys77Tyr)	Pathogenic (Mar 1, 2003)
14	c1746T>C	association (Jul 1, 2015)

Table 3: List of known mutations demonstrated by ClinVar. (http:// www.ncbi.nlm.nih.gov/clinvar/?term=umod%5Bgene%5D)

The purine metabolism end product -urate- [17], is freely filtered by the glomerulus and mainly reabsorbed, as only 10% of its primary filtration exerts in urine [18]. Despite well recognition of the urate Page 3 of 4

transport mechanisms in the proximal tubule (PT), its permeability in the distal segments of the nephron has not been described [19].

Uromodulin (or Tamm-Horsfall) protein as the major component of urinary casts and the most abundant urine protein component is specifically synthesized in the thick ascending limb of the Henle loop. As a pro-inflammatory protein, it may activate neutrophils, and stimulate monocyte proliferation for cytokines and gelatinases releases [20]. A significant reduced urinary level of *UMOD* in the patients with FJHN has been documented by several independent survise [21,22].

UMOD mutation may cause either medullary cystic kidney disease type 2 (MIM 603860) or familial juvenile hyperuricemic nephropathy (MIM 162000). Therefore, as uromodulin-associated kidney disease (UAKD) [23], both are autosomal dominant tubulointerstitial kidney disorders.

To date, 51 *UMOD* mutations have been reported which all of them (except three in-frame deletions) are nonsense variations. In more than 50% (28/51) of these mutations, one of the conserved cysteine residues is affected. Meanwhile most of the *UMOD* mutations cause protein misfolding, via affecting the disulfide bond or destabilizing the structure of EGF-like domains. *UMOD* mutations are mainly clustered (94%) in the N-terminal half of the protein encoded by exons 3 and 4. Only three reported mutations occurred in exons 5 and 7 affecting residues within the ZP domain [24-26].

A decrease in renal failure progression via lowering serum urate is still controversy, due to a start with a xanthine oxidase inhibitor early in the course of the disease in the studies reporting benefit [27].

This study reports the first case of UAKD in Iran. Molecular genetic analysis revealed a heterozygote substitution, c.589G>T; p.E197X. Glutamic acid 197 resides in a highly conserved domain of the protein that is preserved among human, chimpanzee, mouse, rat, pig, bovine and sheep.

To date, more than 14 mutations have been described to cause FJHN, mostly in coding regions (Table 3). There does not appear to be a "hot spot", missense and nonsense mutations are scattered in coding regions and splice sites. The majority of alterations that lead to UAKD are missense mutations resulting in amino acid change and consequently the proper function of protein. Some reports also described mutations in non-coding regions, which mostly affect mRNA splicing (such as IVS1+2T>C and g.IVS1+2_3insT) [28,29]. Recently, in a family that showed C135G mutation in *UMOD*, Kuma and colleagues discovered a moderate kidney filtration abnormality [30].

In most of the FJHN patients, a *UMOD* mutation has been detected in an autosomal dominant manner. By the other word, various *UMOD* heterozygous missense mutations have been revealed in the families with FJHN.

Acknowledgement

This study was supported by Research deputy, IUMS; and also supported by the Intramural Research Program of NHGRI.

Also, NIH Undiagnosed Diseases Program, Common Fund, Office of the Director, NIH, Bethesda, Maryland, USA & Office of the Clinical Director, NHGRI, National Institutes of Health, Bethesda, Maryland, USA. Citation: Malakoutian T, Amouzegar A, Vali F, Asgari M, Behnam B (2016) First Report of Familial Juvenile Hyperuricemic Nephropathy (FJHN) in Iran Caused By a Novel *De Novo* Mutation (E197X) in *UMOD*. J Mol Genet Med 10: 218. doi:10.4172/1747-0862.1000218

References

- 1. Turner JJ, Stacey JM, Harding B, Kotanko P, Lhotta K, et al. (2003) Uromodulin mutations cause familial juvenile hyperuricemic nephroapathy. J Clin Endocrinol Metab 88: 1398-1401.
- Kudo E, Kamatani N, Tezuka O, Taniguchi A, Yamanaka H, et al. (2004) Familial juvenile hyperuricemic nephropathy: detection of mutations in the uromodulin gene in five Japanese families. Kidney Int 65: 1589-1597.
- Kumar S (2007) Mechanism of injury in uromodulin-associated kidney disease. J Am Soc Nephrol 18: 10-12.
- 4. Kudo E, Itakura M (2008) Familial juvernile hyperuricemic nephropathy (FJHN). Nippon Rinsho 66: 683-686.
- Puig JG, Miranda ME, Mateos FA, Picazo ML, Jimenez ML, et al. (1993) Hereditary nephropathy associated with hyperuricemia and gout. Arch Intern Med 153: 357-365.
- 6. Lhotta K, Gehringer A, Jennings P, Kronenberg F, Brezinka C, et al. (2009) Familial juvenile hyperuricemic nephropathy: report on a new mutation and a pregnancy. Clin Nephrol 71: 80-83.
- Prieto C, Berrocal T (1994) Ultrasound imaging and colour doppler sudies in familial nephropathy associated with hyperuricemia (FNAH): The Spanish Group for the study of FNAH. Adv Exp Med Biol 370: 65-68.
- Sebesta I, Krijt J, Pavelka K, Maly J, Simmonds HA, et al. (1994) Familial juvenile hyperuricemic nephropathy in adolescents. Adv Exp Med Biol 370: 73-76.
- Stibůrková B, Majewski J, Sebesta I, Zhang W, Ott J, et al. (2000) Familial juvenile hyperuricemic nephropathy: localization of the gene on chromosome 16p11.2-and evidence for genetic heterogeneity. Am J Hum Genet 66: 1989-1994.
- Cameron JS, Moro F, Simmonds HA (1993) Gout, uric acid and purine metabolism in paediatric nephrology. Pediatr Nephrol 7: 105-118.
- Dahan K, Fuschshuber A, Adamis S, Smaers M, Kroiss S, et al. (2001) Familial juvenile hyperuricemic nephropathy and autosomal dominant medullary cystic kidney disease type 2: Two facets of the same disease? J Am Soc Nephrol 12: 2348-2357.
- 12. Pirson Y, Loute G, Cosyns JP, Dahan K, Verellen C (2000) Autosomaldominant chronic interstitial nephritis with early hyperuricemia. Adv Nephrol Necker Hosp 30: 357-369.
- Thompson GR, Weiss JJ, Goldman RT, Rigg GA (1978) Familial occurrence of hyperuricemia, gout, and medullary cystic disease. Arch Intern Med 138: 1614-1617.
- 14. Burke JR, Inglis JA, Craswell PW, Mitchell KR, Emmerson BT (1982) Juvenile nephronophthisis and medullary cystic disease--the same disease (report of a large family with medullary cystic disease associated with gout and epilepsy). Clin Nephrol 18: 1-8.
- 15. Stavrou C, Pierides A, Zouvani I, Kyriacou K, Antignac C, et al. (1998) Medullary cystic disease with hyperuricemia and gout in a large cypriot family: No allelism with nephronophthisis type I. Am J Med Genet 77: 149-154.
- Scolari F, Ghiggeri GM, Casari G, Amoroso A, Puzzer D, et al. (1998) Autosomal dominant medullary cystic disease: A disorder with variable

clinical pictures and exclusion of linkage with the NPH1 locus. Nephrol Dial Transplant 13: 2536–2546.

- Oda M, Satta Y, Takenaka O, Takahata N (2002) Loss of urate oxidase activity in hominoids and its evolutionary implications. Mol Biol Evol 19: 640-653.
- Roch-Ramel F, Guisan B (1999) Renal transport of urate in humans. News Physiol Sci 14: 80-84.
- Burckhardt G, Pritchard JB (2000) Organic anion and cation antiporters. In: The kidney, physiology and pathophysiology, Seldin DW, Giebisch G, (eds.) Philadelphia, Lippincott Williams & Wilkins, pp 193-222.
- Bates JM, Raffi HM, Prasadan K, Mascarenhas R, Laszik Z, et al. (2004) Tamm-Horsfall protein knockout mice are more prone to urinary tract infection: rapid communication. Kidney Int 65: 791-797.
- Dahan K, Devuyst O, Smaers M, Vertommen D, Loute G, et al. (2003) A cluster of mutations in the UMOD gene causes familial juvenile hyperuricemic nephropathy with abnormal expression of uromodulin. J Am Soc Nephrol 14: 2883-2893.
- 22. Hoyer JR (1980) Tubulointerstitial immune complex nephritis in rats immunized with Tamm-Horsfall protein. Kidney Int 17: 284-292.
- 23. Hart T, Gorry M, Hart P, Woodard A, Shihabi Z, et al. (2002) Mutations of the UMOD gene are responsible for medullary cystic kidney disease 2 and familial juvenile hyperuricaemic nephropathy. J Med Genet 39: 882-892.
- 24. Tinschert S, Ruf N, Bernascone I, Sacherer K, Lamorte G, et al. (2004) Functional consequences of a novel uromodulin mutation in a family with familial juvenile hyperuricaemic nephropathy. Nephrol Dial Transplant 19: 3150-3154.
- 25. Williams SE, Reed AA, Galvanovskis J, Antignac C, Goodship T, et al. (2009) Uromodulin mutations causing familial juvenile hyperuricaemic nephropathy lead to protein maturation defects and retention in the endoplasmic reticulum. Hum Mol Genet 18: 2963-2974.
- 26. Lee DH, Kim JK, Oh SE, Noh JW, Lee YK (2010) A case of familial juvenile hyperuricemic nephropathy with novel uromodulin gene mutation, a novel heterozygous missense mutation in Korea. J Korean Med Sci 25: 1680-1682.
- Stacey JM, Turner JJ, Harding B, Nesbit MA, Kotanko P, et al. (2003) Genetic mapping studies of familial juvenile hyperuricemic nephropathy on chromosome 16p11-p13. J Clin Endocrinol Metab 88: 464-470.
- Trudu M, Janas S, Lanzani C, Debaix H, Schaeffer C, et al. (2013) Common noncoding UMOD gene variants induce salt-sensitive hypertension and kidney damage by increasing uromodulin expression. Nat Med 19: 1655-1660.
- 29. Ledo N, Ko YA, Park AS, Kang HM, Han SY, et al. (2015) Functional genomic annotation of genetic risk loci highlights inflammation and epithelial biology networks in CKD. J Am Soc Nephrol 26: 692-714.
- 30. Kuma A, Tamura M, Ishimatsu N, Miyamoto T, Serino R, et al. (2015) A novel UMOD gene mutation associated with uromodulin-associated kidney disease in a young woman with moderate kidney dysfunction. Intern Med 54: 631-635.