

Journal of Cytology & Histology

Case Report Open Access

Littoral Cell Angiomatosis: Splenic Lesions in a Patient with Follicular Non Hodgkin Lymphoma

Friederike Braulke¹, Laszlo Füzesi², Lorenz Trümper¹ and Jörg Bäsecke^{3*}

- ¹Department of Hematology and Oncology, University of Göttingen, Göttingen, Germany
- ²Department of Pathology, Klinikum Kempten-Allgäu, Kempten, Germany
- ³Department of Hematology and Oncology, St.-Josephs Hospital, Cloppenburg, Germany

Case Report

A 67 year old patient was diagnosed with grade I extranodal follicular lymphoma of the parotid gland. She suffered from a painless swelling of the right parotid gland. No other symptoms, especially no B-symptoms were present on admission. The physical examination as well as the laboratory study was all normal. Histological, immunhistochemical and molecular genetic workup of the parotid gland showed an infiltration by a population of small CD20- and CD10-positive clonal B-cells, consistent with an extranodal follicular Non Hodgkin Lymphoma (FL), grade I. The staging examinations (CAT scan, bone marrow trephine)

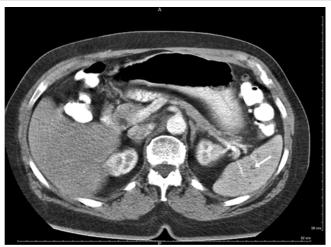

Figure 1: CT scan with multiple hypoattenuating splenic lesions (white arrow).

(CD 68) properties, indicative of a littoral cell angioma (LCA) of the spleen (Figure 2 white arrow) beneath physiological lymphoid follicles (Figure 2, black arrow). The LCA is a rare splenic vascular tumor that derives from littoral cells which cover the splenic sinus channels of the red pulp. It was first described in 1991, normally shows a benign behavior and can be associated with solid and haematological neoplasias. Characteristic, but not specific CAT-findings are multiple defects in the spleen with low contrast. To exclude malignant primary splenic entities such as an angiosarcoma, splenic metastases, or, as suspected here, a lymphoma infiltration, a splenectomy is advisable in most cases [2]. In our patient, a splenic involvement of the spleen could be ruled out, and she underwent an involved field radiation and is still in remission 5 years later. References 31: 1860-1861.

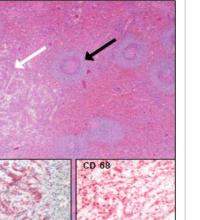

Figure 2: Hematoxylin-eosin stain (x10) with physiological lymph follicles (black arrow) and littoral cell angioma (white arrow) which is CD20 negative and CD34 and CD68 positive.

CD 34

1. Carbone PP, Kaplan HS, Musshoff K, Smithers DW, Tubiana M (1971) Report of the Committee on Hodgkin's Disease Staging Classification. Cancer Res

showed no further lymphoma involvement apart from multiple

hypoattenuating lesions in the spleen suspicious of a splenic infiltration

of the lymphoma (Figure 1, white arrow). Since the treatment approach

for a limited stage IEA (FLIPI 1) FL is curative, whereas a more

extensive Ann Arbor stage [1] IIIEA (FLIPI 2) with spleen involvement

is palliative, splenectomy was performed to define the exact stage of the

disease. The histological workup showed multiple anastomosing neo-

vascular channels lined by cells which have endothelial and histocytic

2. Abbott RM, Levy AD, Aguilera NS, Gorospe L, Thompson W (2004) Primary vascular neoplasms of the spleen: radiologic-pathologic correlation. Radiographics 24: 1137-1163.

*Corresponding author: Jörg Bäsecke, Department of Haematology and Oncology, St.-Josephs Hospital, Cloppenburg, Germany, Am Krankenhaus 15, 49661 Cloppenburg, Germany, Tel: +49-4471-161930; Fax: +49-4471-161931; E-mail: jbaesec@gwdg.de

Received February 26, 2014; Accepted March 20, 2014; Published March 22,

Citation: Braulke F, Füzesi L, Trümper L, Bäsecke J (2014) Littoral Cell Angiomatosis: Splenic Lesions in a Patient with Follicular Non Hodgkin Lymphoma. J Cytol Histol 5: 232. doi:10.4172/2157-7099.1000232

Copyright: © 2014 Braulke F, et al. This is an open-access article distributed under the terms of the Creative Commons Attribution License, which permits unrestricted use, distribution, and reproduction in any medium, provided the original author and source are credited