

Journal of Clinical Case Reports

Case Report Open Access

Pulmonary Sclerosing Pneumocytoma: Case Report and Review of the Literature

Lamia Ouafi^{1*}, Elizabeth Longchampt², Edouard Sage³ and Catherine Daniel⁴

- ¹Department of Pathology, Institut Curie, 26, rue d'Ulm 75248, Paris Cedex 05, France
- ²Department of Pathology, Hôpital Foch, 40 rue Worth 92151, SURESNES, France
- ³Department of Thoracic Surgery, Hôpital Foch, 40 rue Worth 92151, SURESNES, France
- ⁴Department of Medical Oncology, Institut Curie, 26, rue d'Ulm 75248, Paris Cedex 05, France

Abstract

Aims: Pulmonary sclerosing pneumocytoma is a rare benign neoplastic tumour. It is often discovered incidentally in chest X-ray or chest CT scan performed for others reasons. We present here a case of pulmonary sclerosing pneumocytoma and discuss the clinical, histopathological features and treatment of this tumour in light of the data of the literature.

Methods and Results: We report the case of pulmonary sclerosing pneumocytoma found in 66-year-old woman on chest CT scan performed for staging of a breast cancer. The patient underwent a left lower lobectomy and ipsilateral médiastinal lymph node dissection because frozen section examination suggested papillary adenocarcinoma.

Conclusion: Most occurrences of pulmonary sclerosing pneumocytoma is often discovered incidentally. It is a rare benign tumour that frozen section examination is unable to diagnosis them in 25 to 56% of cases. The prognosis after surgical resection is excellent.

Keywords: Sclerosing pneumocytoma; Lung; Rare benign tumor; Incidentally

Case Report

A 66-year-old woman was referred to our institution in April 2012 for management of invasive lobular carcinoma of the right breast. Chest CT scan performed on 12.04.2012 for staging of the breast cancer demonstrated an isolated pulmonary nodule measuring about 1 cm in the left lower lobe (Figure 1). The patient reported no respiratory symptoms and was a non-smoker. Positron emission tomography performed on 10.05.2012 revealed the left lower lobe pulmonary nodule, which was very slightly hypermetabolic (SUV max: 1.4). Right total mastectomy and axillary lymph node dissection were performed on 30.05.2012. Histological examination concluded on a 30 mm invasive lobular carcinoma, histoprognostic grade EE II, associated with invasion of 18 out of 37 axillary lymph nodes. The patient was treated by adjuvant radiation therapy and hormonal therapy with Femara (letrozole). CTguided chest aspiration of the left lower lobe pulmonary nodule proved to be impossible. After discussion at the multidisciplinary consultation meeting, surgical resection was performed on 3.10.2012. Frozen section examination suggested papillary adenocarcinoma. Left lower lobectomy and ipsilateral mediastinal lymph node dissection were then

Figure 1: Chest CT scan on 12.04.2012.

performed. Macroscopic examination of the cut surface of the resection specimen revealed a circumscribed, yellowish nodule measuring 0.8 x 0.7 cm, with a solid appearance and haemorrhagic zones that did not appear to invade the pleura. On histological examination, the tumour was composed of a double cell contingent with a papillary architecture (Figure 2). One contingent lined the axis of the papillae, composed

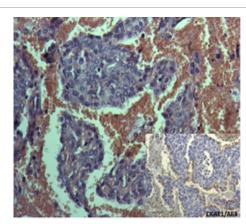

Figure 2: HES-stained histology slide clearly showing the double cell contingent with a papillary architecture: a surface contingent and a stromal contingent in the axis of the papillae (H and E, x 200). The inset in the bottom right corner shows a higher power view of cytokeratin AE1/AE 3 immunohistochemistry demonstrating the existence of two cell populations: negative round stromal cells and positive surface cuboid cells (x 200).

*Corresponding author: Lamia Ouafi, Department of Pathology, Institut Curie, 26, rue d'Ulm 75248, Paris Cedex 05, France, Tel: 0033144324257; Fax: 0033153104010; E-mail: lamia.ouafi@curie.fr

Received April 04, 2015; Accepted June 18, 2015; Published June 22, 2015

Citation: Ouafi L, Longchampt E, Sage E, Daniel C (2015) Pulmonary Sclerosing Pneumocytoma: Case Report and Review of the Literature. J Clin Case Rep 5: 544. doi:10.4172/2165-7920.1000544

Copyright: © 2015 Ouafi L, et al. This is an open-access article distributed under the terms of the Creative Commons Attribution License, which permits unrestricted use, distribution, and reproduction in any medium, provided the original author and source are credited.

of cuboid cells with round nuclei and no visible nucleoli. The other contingent was situated in the axis of the papillae and was composed of small round cells with more or less clearly visible cytoplasmic limits, with nuclei comprising fine chromatin and a small nucleolus. No mitotic figures were observed. Haemorrhagic changes were noted. Immunohistochemistry showed that stromal cells were EMA (+), TTF1 (+), pancytokeratin AE1/AE (-) and that surface cells were EMA (+), TTF1 (+), and pancytokeratin AE1/AE (+) (Figure 2). The definitive histological examination concluded on sclerosing pneumocytoma with no hilar and/or mediastinal lymph node invasion.

Discussion

We report a case of pulmonary sclerosing pneumocytoma and discuss the clinical and histopathological features and the treatment of this very rare lung tumour in the light of the data of the literature.

Pulmonary sclerosing pneumocytoma, is a benign tumour that was described for the first time by Liebow and Hubbell in 1956 [1]. It is a rare lung tumour, accounting for approximately 1% of all benign lung tumours. It predominantly affects women in the fifth decade [2-4] and has a higher incidence in Asia, similar to that of carcinoid tumours [3,4].

The majority of patients are asymptomatic and the lung lesion is usually discovered incidentally on chest x-ray or chest CT scan. Only a few patients have reported clinical symptoms such as cough, breathing difficulties, chest pain and/or haemoptysis [2-4].

In the great majority of cases, sclerosing pneumocytoma presents as a solitary, homogeneous, well delineated nodule or peripheral mass [2-4]. The frequent presence of a haemorrhagic component is responsible for marked contrast enhancement on computed tomography and a high-intensity signal on magnetic resonance imaging. An "air meniscus sign" is frequently observed around the tumour [4]. Although benign, the great majority of sclerosing pneumocytoma present increased uptake on ¹⁸FDG positron emission tomography with standardized uptake values (SUV) that are significantly correlated with tumour size [5].

Macroscopic examination of sclerosing pneumocytoma reveals a well circumscribed solid nodule sometimes associated with the presence of haemorrhagic changes and more rarely cystic changes or calcifications. In a series of 100 cases, the mean tumour diameter was 2.6 cm. In 96% of cases, the tumour presented as a solitary nodule, while multiple nodules were observed in only 4% of cases [2]. On histological examination, two cellular contingents are always present, central round stromal cells and peripheral cuboid cells, with a variable architecture, papillary, sclerotic, solid and haemorrhagic [2], and a low mitotic index (usually less than 1 per 10 high power fields) [6]. Calcifications, or more rarely adipose tissue, tumourlets, or exceptionally an associated carcinoid tumour may be observed [2]. Immunohistochemistry reveals TTF1 (+) and EMA (+) stromal and peripheral cells, but pancytokeratin negative in stromal cells, in more than 90% of cases (Figure 2) [2]. Differential diagnoses include a metastatic renal cell carcinoma, clear cell 'sugar' tumour, carcinoid and papillary pulmonary epithelial neoplasms. Sclerosing pneumocytoma can be usually be distinguished from these by bland cytology, heterogeneous architecture and a characteristic immunostaining pattern. Kim et al. reported that cytoplasmic and membrane labelling with anti-Ki67 (MIB-1) antibody and a low Ki-67 proliferation index can be useful to distinguish pulmonary sclerosing pneumocytoma from non-small cell lung carcinoma [6].

Surgical resection allows histological diagnosis in the majority of cases. Frozen section examination is unable to diagnose sclerosing

pneumocytoma in 25 to 56% of cases. In our case, frozen section examination suggested a diagnosis of malignant adenocarcinoma with a papillary architecture.

The pathogenesis of this tumour has not been fully elucidated. Multiple origins have been proposed since the first description of this tumour in 1956: endothelial, mesothelial, mesenchymal, neuroendocrine and bronchiolar and alveolar pulmonary epithelial cells. The morphology of surface cells is similar to type II pneumocytes, while no equivalent of stromal cells is present in the normal lung. The positive TTF1 and EMA staining of the two contingents combined with the absence of expression of surfactant A and B proteins confirm the epithelial origin of the tumour, derived from primary undifferentiated respiratory epithelium. Molecular studies demonstrate the monoclonal nature of the two cell types, indicating that pulmonary sclerosing pneumocytoma constitutes a true tumour and not a hamartoma [2].

Pulmonary sclerosing pneumocytoma is now generally considered to be benign lesion and surgical resection alone is considered to be curative. However, some authors consider it as a potentially low-grade malignant tumour, as several cases of lymph node metastases [7,8] and postoperative local recurrences [9] have been reported. The need for lymph node dissection, in view of the possibility of local lymph node invasion in 2 to 4% of cases, remains controversial [10]. The prognosis after surgical resection is excellent, even in the presence of lymph node metastases, multiple lesions or recurrences [3]. Although it is generally a benign disease, follow-up is necessary.

References

- Liebow AA, Hubbell DS (1956) Sclerosing hemangioma (histiocytoma, xanthoma) of the lung. Cancer 9: 53-75.
- Devouassoux Shisheboran M, Hayashi T, Linnoila RI, Koss MN, Travis WD (2000) A clinicopathologic study of 100 cases of pulmonary sclerosing hemangioma with immunohistochemical studies. Am J Surg Pathol 24: 906 -916.
- 3. Lei Y, Yong D, Jun-Zhong R, Zhi Y, Zi-Tong W (2012) Treatment of 28 patients with sclerosing hemangioma of the lung. J Cardiothorac Surg 7: 3.
- Park JS, Kim K, Shin S, Shim H, Kim HK (2011) Surgery for pulmonary sclerosing Hemangioma: lobectomy versus limited resection. Korean J Thorac Cardiovasc Surg 44: 39-43.
- Lee E, Park CM, Kang KW, Goo JM, Kim MA, et al. (2013) 18F-FDG PET/CT features of pulmonary sclerosing hemangioma. Acta Radiol 54: 24-29.
- Kim BH, Bae YS, Kim SH, Jeong HJ, Hong SW, et al. (2013) Usefulness of Ki-67 (MIB-1) immunostaining in the diagnosis of pulmonary sclerosing hemangiomas. APMIS 121:105-110.
- Chien NC, Lin CW, Tzeng JE (2009) Sclerosing haemangioma with lymph metastasis. Respirology 14: 614-616.
- 8. Jungraithmayr W, Eggeling S, Kudwig C, Kayser G, Passlick B (2006) Sclerosing hemangioma of the lung: a benign tumour with potential for malignancy? Ann Thorac Cardiovasc Surg 12: 352 -354.
- Wei S, Tian J, Song X, Chen Y (2008) Recurrence of pulmonary sclerosing hemangioma. Thorac Cardiovasc Surg 56: 120-122.
- Situ DR, Long H, Ma GW, Lin ZC, Yun JP, et al. (2008) Diagnosis and therapeutics of 24 cases of pulmonary sclerosing hemangioma. Ai Zheng 8: 86-865.