# & Diagnosis

# Slurred Speech Spells Trouble...

Hilary Wyllie<sup>1</sup>, Carlo Canepa<sup>2\*</sup> and Titilopemi Oladosu<sup>3</sup>

- <sup>1</sup>Department of Stroke and Neurology, James Paget University Hospital, UK
- <sup>2</sup>Department of Stroke/Care, James Paget University Hospital, UK
- <sup>3</sup>Department of Stroke, NHS Foundation Trust, James Paget University Hospital, UK

#### **Abstract**

An 86-year-old lady was referred to the TIA clinic with recurrent episodes of slurred speech, disorientation and flashing lights in her vision. She was known to have difficult to control hypertension and atrial fibrillation, but had been stable on warfarin for many years with no previous vascular events or bleeding episodes. MRI imaging showed a large number of cerebral microbleeds in a lobar distribution, and also 2 small acute subcortical infarcts in the right frontal lobe. The appearances overall were suggestive of cerebral amyloid angiopathy. Her recurrent and stereotyped symptoms were felt to be more in keeping with transient focal neurological events (TFNE) related to cerebral amyloid angiopathy rather than TIAs. However, this left us with a dilemma as to whether to stop or continue warfarin treatment in the light of her acute infarcts and established atrial fibrillation.

Keywords: Cerebral amyloid angiopathy; Hypertension; Atrial fibrillation; Transient focal neurological events; Warfarin

#### Introduction

It is increasingly common to see older patients with multiple intracerebral pathologies which put them at risk of vascular events. Cerebral amyloid angiopathy is an under-recognised cause of transient focal neurological symptoms in the TIA clinic. Appropriate and timely use of MRI imaging can aid the correct diagnosis. This case however also illustrates the difficulty of balancing the risks and benefits of treatment where there is more than one pathology present.

#### **Case Presentation**

An 86-year-old lady requested a visit from her GP following an episode of difficulty forming words and seeing flashing lights in her right eye. There was no facial or limb weakness, swallowing difficulty or headache, and she did not feel systemically unwell. Her son reported that she had been generally tired and less mobile recently. She was taking warfarin for atrial fibrillation, and her most recent INR was in range. She also had a long history of difficult to control hypertension, for which she was taking doxazosin 8 mg, metoprolol 50 mg, bendroflumethiazide 2.5 mg, Losartan 50 mg, and digoxin 62.5 mcg.

Her blood pressure was very high and the GP discussed the patient by telephone with the stroke nurse specialist on call, who recommended an increase in her doxazosin dose and referral to the next TIA clinic as the neurological symptoms had fully resolved.

At the TIA clinic she recalled recurrent stereotyped episodes of disorientation, difficulty with speech and dizziness over the last 3 months. Her family also reported that she had had some episodes of transient amnesia and somnolence. There was no other past medical history of note, but she did report that her sister had a diagnosis of cerebral amyloid angiopathy.

Clinic blood pressure was elevated at 180/80. Examination revealed mild proximal weakness in both legs, consistent with her poor mobility, and bilateral pedal oedema, but there were no other abnormal neurological findings. She was in AF with a rate of 71, heart sounds were normal, and she had a few bibasal fine crepitations in her chest. Blood tests showed a slightly elevated random glucose of 11, cholesterol of 5.2, and INR within the therapeutic range at 2.36.

As the symptoms were not typical of TIA, an MRI scan with diffusion weighted and gradient echo sequences was arranged.

MRI scan showed two small areas of restricted diffusion indicating acute infarction on in the right posterior frontal lobe, immediately superior to the corpus callosum, and another smaller area in subcortical white matter of the posterior parietal lobe (Figure 1). There were also small well defined foci of susceptibility artefact scattered throughout both cerebral hemispheres, suggestive of cerebral microbleeds (Figures 2-4). The scan appearances overall were consistent with cerebral amyloid angiopathy.

The diagnostic possibilities at this stage included acute infarct or TIA (possibly related to atrial fibrillation), or transient focal neurological events related to her amyloid angiopathy.

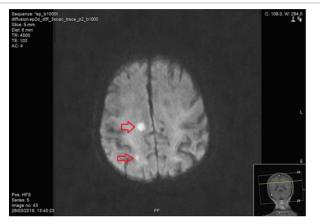

160x112mm (600 x 600 DPI)

Figure 1: Diffusion weighted MRI image showing 2 small acute ischemic strokes

\*Corresponding author: Canepa Carlo, Department of Stroke/Care, James Paget University Hospital, UK, Tel: + 01493 452452; E-mail: Carlo.Canepa@jpaget.nhs.uk

Received March 13, 2017; Accepted April 24, 2017; Published April 26, 2017

Citation: Wyllie H, Canepa C, Oladosu T (2017) Slurred Speech Spells Trouble..... J Mol Biomark Diagn 8: 339. doi: 10.4172/2155-9929.1000339

Copyright: © 2017 Wyllie H, et al. This is an open-access article distributed under the terms of the Creative Commons Attribution License, which permits unrestricted use, distribution, and reproduction in any medium, provided the original author and source are credited.

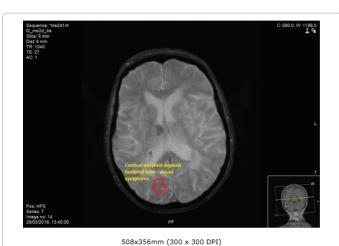

Figure 2: T2\* image showing a possibly symptomatic microbleed in the occipital lobe.

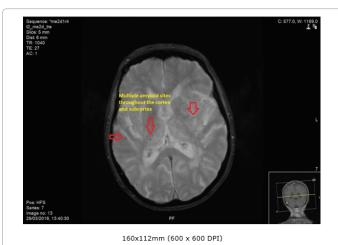

Figure 3: T2\* MRI images showing multiple cortical and subcortical microbleeds.

The patient was experiencing recurrent stereotyped episodes of neurological symptoms which were not typical of TIA or acute cerebral ischemia, and did not correlate well with the acute infarcts visible on the MRI. TIAs typically cause a transient loss of function that can be localised to one vascular territory. They do not usually cause positive symptoms such as flashing lights or paraesthesiae, which are more typically associated with seizures or migraine.

This lady's events however involved both positive and negative symptoms affecting different territories. Stereotyped episodes involving multiple territories could also be due to migraine. However, it would be unusual for migraine to present for the first time in an 86 year old. Her episodes were briefer than a typical aura and also did not display a typical rate of progression, as all the symptoms were present within a few minutes.

In the light of the MRI findings of multiple cortical microbleeds, we felt that this patient's symptomatic episodes were most likely to be transient focal neurological events (TFNE) related to cerebral amyloid angiopathy (sometimes known as amyloid spells).

# Investigations

FBC, ESR, U&E, LFT, cholesterol, coagulation screen ECG, MRI scan.

# Differential diagnosis

Right posterior frontal lobe infarcts TIAs related to AF Transient focal neurological events (TFNE) related to cerebral amyloid angiopathy.

#### **Treatment**

There is currently no specific treatment for cerebral amyloid angiopathy. Tight blood pressure control is beneficial in minimising the risk of ICH, so her antihypertensive treatment was increased and early follow up was arranged with her GP. Her long term anticoagulation presented a dilemma, as the risk of ICH associated with anticoagulation in the context of cerebral microbleeds is controversial. Ultimately since she had been stable on warfarin for many years without any bleeding episodes, and she had evidence of recent cortical infarcts on MRI, we decided to continue her anticoagulation.

### Outcome and follow-up

She was reviewed in the outpatient clinic 2 months later and was doing well, with no further neurological episodes.

# Discussion

Including very brief review of similar published cases (how many similar cases have been published).

Cerebral amyloid angiopathy (CAA) is common and probably underdiagnosed. One study found evidence of CAA in 57% of an autopsy series of patients aged 59-101, with the incidence increasing with age [1]. Conclusive evidence can only be obtained from brain biopsy or autopsy demonstrating amyloid deposition in cerebral arterioles. However the Boston criteria, supported by imaging evidence, are widely used to diagnose probable CAA in the absence of biopsy [2]. The central pathology in sporadic CAA is deposition of beta-amyloid protein in the walls of leptomeningeal arteries and arterioles [3]. This is thought to increase the fragility of the vessels and often results in tiny areas of asymptomatic bleeding which are visible on haem-sensitive MRI sequences (T2\*, gradient echo or susceptibility weighted MRI). The most significant clinical manifestation is lobar intracerebral haemorrhage, which may be recurrent. CAA also correlates with an increased risk of ischemic stroke, leukoaraiosis, and cognitive decline.

Cerebral microbleeds, as seen in this patient (Figures 3 and 4) are thought to be due to small quantities of blood leaking from a damaged vessel [4]. These are usually controlled by normal haemostasis and so do not generally cause symptoms. Deep microhaemorrhages may be due to hypertensive arteriopathy, but a lobar distribution of CMBs is more strongly associated with CAA.

This patient presented a variety of non-specific symptoms, which were difficult to localize with certainty to one part of the brain. Nevertheless, based on her risk factors and MRI findings, we were able to roughly distinguish between cortical and subcortical etiologies, and propose the likely sites for the transient focal neurological episodes (TFNE), which the patient presented.

We believe that the two acute ischemic strokes seen on MRI-DWI (Figure 1) are most likely related to her atrial fibrillation. Fortunately, these events went unnoticed by the patient, as they did not cause any focal neurology. On the other hand, we propose that her transient focal episodes relate to the variety of amyloid deposits seen throughout the brain. For example, the visual symptoms – flashing, colorful lights – are most likely related to the posterior microbleed sites (Figure 2); the episodes of disorientation and dysarthria could potentially be traced back to the multiple cortical and subcortical amyloid sites (Figures 3 and 4).

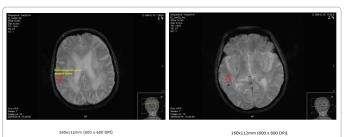

Figure 4: (A and B) T2\* images showing possibly symptomatic cortical microbleeds in the right temporal lobe.

A retrospective case series in 2013 including a systematic review of all published case reports suggested that the incidence of transient focal neurological episodes in patients with diagnosed CAA was 14.5% [5]. In spite of this the diagnosis is not always considered in patients referred to the TIA or stroke clinic with transient symptoms.

A wide variety of clinical syndromes of TFNE have been recognised in patients with CAA.

- 1. TIA like TFNE episodes with focal weakness or dysphasia.
- 2. Migraine-like TFNE episodes with spreading paresthesias or visual symptoms of flashing lights or zig zags.
  - 3. Partial seizure-like episodes with limb shaking.

The mechanism of TFNE in cerebral amyloid angiopathy is not well understood. They have been variously attributed to seizure activity, microbleeds or focal ischemia. However in the review noted above TFNE correlated best with evidence of cortical siderosis, cortical microbleeds or focal subarachnoid haemorrhage, suggesting that they are more likely to be a symptom of haemorrhage than of focal ischemia [5]. In addition although the numbers were small these symptoms seemed to be associated with a relatively high risk of future ICH.

This patient additionally presented us with a therapeutic dilemma as she was already anticoagulated on warfarin for atrial fibrillation. Her CHADS2-Vasc2 score was suggesting an annual risk of embolic stroke of 6.7%, and she had been stable for many years on warfarin. Her HAS-Bled score was suggesting an average risk of a significant bleeding event of 4.1% per year. However the potential additional risks of anticoagulation in the context of CAA and cerebral micro bleeds are not well characterised. Theoretically anticoagulation could increase the risk of one of these microbleeds expanding and resulting in a symptomatic intracerebral haemorrhage.

# Conclusion

As yet there have been no prospective studies looking specifically at anticoagulant risk and CMBs. An association between CMBs and ICH on warfarin has been observed [6], but prospective studies of patients with CMBs after ischemic stroke have produced conflicting results [7].

The largest prospective study in an East Asian population found an increased risk of ICH in patients with higher numbers of CMBs [8]. However a later study in Europe found an increased risk of ischemic stroke in patients with CMBs and no clear increase in ICH [9]. The "Clinical Relevance of Microbleeds in Stroke Study" (CROMIS-2) AF arm has been designed specifically to address this important question [10].

# **Learning Points**

- 1. Transient focal neurological attacks associated with CAA should be considered as a differential diagnosis of TIA especially in older patients.
- 2. Attacks are often recurrent and stereotyped, but may take the form of positive (migraine-like) or negative (TIA-like) symptoms.
- 3. MRI with  $T2^*$  sequences is essential to make the diagnosis, and should be requested in a timely fashion in cases of atypical or recurrent TIA.
- 4. Antiplatelet agents should be avoided if a diagnosis of CAA with TFNE is suspected as the risk of future haemorrhage appears to be high.
- 5. A decision on anticoagulation requires careful consideration of the possible risks and benefits to an individual patient.

#### References

- Yamada M, Tsukagoshi H, Otomo E, Hayakawa M (1987) Cerebral amyloid angiopathy in the aged. J Neurol 234: 371-376.
- Knudsen KA, Rosand J, Karluk D, Greenberg SM (2001) Clinical diagnosis of cerebral amyloid angiopathy: Validation of the Boston criteria. Neurology 56: 537-539.
- Vinters HV (1987) Cerebral amyloid angiopathy A critical review. Stroke Am Heart Assoc 18: 311-324.
- Fazekas F, Kleinert R, Roob G, Kleinert G, Kapeller P, et al. (1999)
  Histopathologic analysis of foci of signal loss on gradient-echo T2\*-weighted
  MR images in patients with spontaneous intracerebral hemorrhage: Evidence
  of microangiopathy-related microbleeds. AJNR Am J Neuroradiol 20: 637-642.
- Charidimou A, Peeters A, Fox Z, Gregoire SM, Vandermeerenet Y, et al. (2012) Spectrum of transient focal neurological episodes in cerebral amyloid angiopathy: multicentre magnetic resonance imaging cohort study and metaanalysis. Stroke 43: 2324–2330.
- Lee SH, Ryu WS, Roh JK (2009) Cerebral microbleeds are a risk factor for warfarin-related intracerebral hemorrhage. Neurology 72:171-176.
- Charidimou A, Kakar P, Fox Z, Werring DJ (2013) Cerebral microbleeds and recurrent stroke risk: Systematic review and meta-analysis of prospective ischemic stroke and transient ischemic attack cohorts. Stroke 44: 995.
- Soo YO, Yang SR, Wynnie LWM, Wong A, Fan YH, et al. (2008) Risk vs. benefit of anti-thrombotic therapy in ischaemic stroke patients with cerebral microbleeds. J Neurol. 255: 1679-1686.
- Thijs V, Lemmens R, Schoofs C, Gorner A, Van Damme P, et al. (2010) Microbleeds and the risk of recurrent stroke. Stroke 41: 2005.
- Charidimou A, Wilson D, Shakeshaft C, Ambler G, White M, et al. (2015) The Clinical Relevance of Microbleeds in Stroke Study (CROMIS-2) rationale, design and methods. Int J Stroke 10: 155-161.