

nal of s

**Open Access** 

# Spontaneous Resolution of an Extraforaminal Lumbar Disc Herniation; Report of a Case and Review of the Literature

# Abolfazl Rahimizadeh MD<sup>1\*</sup> and Ava Rahimizadeh BS<sup>2</sup>

<sup>1</sup>Department of Spinal surgery, Pars Advanced and Minimally Invasive Manners Research Center (PAMIM), Affiliated to Iran University of Medical Sciences, Pars Hospital, Tehran, Iran <sup>2</sup>University of Birmingham, UK

#### Abstract

Extraforaminal lumbar disc herniations (ELDHs) are a relatively uncommon cause of lumbar radiculopathy. In the patients suffering this kind of disc herniation, severe intractable radiculopathy due to dorsal root ganglion compression usually leads to surgery. However, although the value of conservative strategy for spontaneous resolution of intracanal lumbar sequestrated disc herniation is a well-known scenario, but it is not verified in extraforaminal disc herniation.

Herein, a 53-year-old man with severe left -sided femoral radiculopathy at the vicinity of L3 which was associated with decreased knee jerk is presented. MRI revealed a huge extraforaminal disc herniation at L3-L4 level on the right side. Surgery was recommended, but since the patient was reluctant to undergo surgery, a period of conservative treatment, with transforaminal block, combined with NSAID's prescription result in dramatic pain amelioration. Control MRI after 3 months showed relative hyperintensity of the corresponding disc. However, MRI at 9- months follow -up where the patient was completely pain free, revealed disappearance of the offending disc. To our knowledge, the scenario of spontaneous resolution of extraforaminal disc herniation has not been reported previously in the literature.

**Keywords:** Extraforaminal lumbar disc herniation; Far lateral approach; MRI; Spontaneous regression

### Introduction

Extraforaminal disc herniation was first reported by Macnab in 1971 who reported two cases of L5 radiculopathy caused by an extraforaminal protrusion of the L5/S1 disc after a failed exploration at L4-L5 level [1]. In 1974, this pathology was designated as extreme lateral disc herniation by Abdullah et al. [2].

Later, far lateral, extra-canalicular and extraforaminal disc herniation were the terminology used instead of extreme lateral [3-5]. Nowadays, with increased availability and use of MRI, more extraforaminal lumbar disc herniations are identified. According to large series, its incidence ranges from 0.24% to 4% of all lumbar disc herniations [6-8].

Because of severe and intractable pain caused by dorsal root ganglion compression, majority of the patients with extraforaminal lumbar disc herniation seek surgical intervention and prefer this mode of treatment to conservative treatment [5]. Survey of the literature shows that only a small number of the patients are managed conservatively. Unfortunately, the mechanism of regression has been not verified in those who recover with conservative treatment.

Herein, the scenario of spontaneous resolution of an extraforaminal lumbar disc herniation demonstrated in periodic MRI is described an adult male for the first time in the literature.

## **Case Report**

A 53-year-old man was admitted because of radicular pain over the anterior aspect of the right thigh for three weeks duration. The radiculopathy was of severe intensity at the beginning (VAS: 10) but had decreased gradually on admission to our institute (VAS: 7). His neurological examination revealed pain at L3 distribution and this was associated with decreased knee jerk and dysesthesia on the lower half of the right thigh. MRI which had performed a week after appearance of pain, in axial view showed a rather huge right-sided extraforaminal disc herniation at L3-L4 level (Figure 1a). Sagittal images showed the medial part of the extruded disc occupying a part of L3-L4 foramen (Figure 1b). Surgery was suggested, but he preferred conservative treatment and refused even endoscopic intervention. In order to diminish pain, transforaminal nerve block was done. This with prescription of NSAIDs and pergabolin resulted in dramatic pain relief. At three months follow-up, T2 weighted MRI revealed relative hyperintensity of the corresponding disc, indicating that the process of liquefaction has started (Figure 2). At 9 -month's follow-up, the patient was completely pain free and this was associated with complete resolution of the extraforaminal disc herniation demonstrated in MRI (Figure 3).

#### Discussion

Extraforaminal lumbar disc herniations are relatively uncommon cause of lower extremity radiculopathy [5-7]. It typically includes a monoradiculopathy which affects the exiting nerve root of the same level [5-8]. This is in contrast to classic posterolateral disc herniation which affects the nerve root leaving at the level below. The specific clinical feature of sequestrated extraforaminal lumbar disc herniation is severe pain from direct dorsal root ganglion compression (DRG) [6,7]. Majority of far lateral disc herniations are sequestrated free fragments with tendency to migrate superiorly and laterally. These kind of lumbar disc herniation most commonly occur at the L3–L4 and L4–L5 intervertebral levels, hence cause femoral radiculopathy in 75% of the patients [8-12]. Femoral nerve traction test is often positive in the discs of these locations and the corresponding knee jerk is often diminished or is absent [5-7]. Extraforaminal disc herniation seldom affects L5-S1 level and if this occurs will result in severe L5 radiculopathy associated

\*Corresponding author: Abolfazl Rahimizadeh, M.D. Head, Department of spinal surgery, PAMIM Research Center, Pars Hospital, Affiliated to Iran University of Medical sciences, 83 Keshawarz Blvd, 15145 Tehran, Iran, Tel: +98 9123226149; E-mail: a\_rahimizadeh@hotmail.com

Received November 30, 2015; Accepted January 05, 2016; Published January 08, 2016

**Citation:** Abolfazl Rahimizadeh MD, Ava Rahimizadeh BS (2016) Spontaneous Resolution of an Extraforaminal Lumbar Disc Herniation; Report of a Case and Review of the Literature. J Spine 5: 282.doi:10.4172/2165-7939.1000282

**Copyright:** © 2016 Abolfazl Rahimizadeh MD, et al. This is an open-access article distributed under the terms of the Creative Commons Attribution License, which permits unrestricted use, distribution, and reproduction in any medium, provided the original author and source are credited.

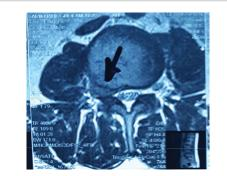

**Figure 1a:** T2-weighted MRI, a week after appearance of pain showing a huge disc at L3-L4 on the right side.

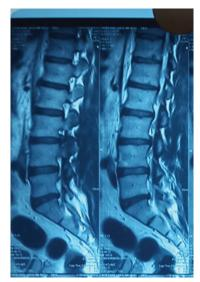

**Figure 1b:** Sagittal image showing partial obstruction of right L3-L4 foramen. Obviously, if parasagittal slices were taken, whole of the sequestrated disc could be clearly seen.

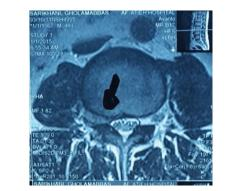

Figure 2: T2- weighted MRI, axial view showing relative hyperintensity of the corresponding disc, indicating that the process of liquefaction has started After 5 months.

with weakness of the dorsiflexion of the foot [1]. Preoperative sensory disturbances are seen in one half to two third of the patients. Low back pain in this type of lumbar disc herniation is relatively mild or absent [5-7].

The precise location of an extraforaminal disc can be best a determined by MRI. MRI with standard axial and para-sagittal views

**is** the diagnostic tool of choice for visualizing the extraforaminal disc herniations [9-11]. Recently, Bakar and Tekkok, in 2015, have proposed the idea of using coronal MRI to better delineate lumbar far lateral disc herniations [12].

In contrast to intracanal lumbar disc herniations where both surgery and conservative treatment are accepted modes in their management, in ELDH, with consideration of intractable pain, majority of the patients seek surgical intervention soon or later [3-7]. Both conventional open far lateral and endoscopic extraforaminal approaches have been described as the accepted surgical modes in extraforaminal disc herniation where the choice of surgery depends on the expertise of the surgeon [13-24].

Overall success rate of surgery in far lateral lumbar disc herniation varies from 68% to 96% [14,20,21,24,25].

However, low morbidity, reduced denervation of the musculature, reduced perineural fibrosis, preservation of spinal stability, and a more rapid recovery are the advantages of endoscopic technique over conventional open discectomy [20-24].

Although, there have been many discussions as to the most suitable surgical approach to an extraforaminal lumbar disc herniation, the value of conservative treatment has been not well appreciated in this kind of disc herniation [13-24]. Furthermore, neither the pathophysiologic mechanism of pain amelioration nor the natural course and the behavior of the offending disc have been verified in the patients suffering from far lateral disc herniation.

Generally, where dehydration and shrinkage have been mentioned as the major contributors in size reduction of protrusions and complete extruded sub-ligamentous intracanal disc herniation, a boichemical enzymatic scenario has been found responsible in gradual resolution of sequestrated disc material [26,27]. Although, the enzymatic process responsible for spontaneous resolution of a sequestrated disc material is a well-known entity which has been described in cervical, thoracic and intracanal epidural lumbar herniations. But, this scenario has been not demonstrated in sequestrated extraforaminal disc herniations.

In this enzymatic scenario, the outer most layer of sequestrated fragment is initially surrounded by neovascularization originated from the local fat tissues and subsequent infiltration of this newly formed network with inflammatory cells resulting in biochemical products which promote the process of spontaneous resolution [28-32]. First of all, the granulation tissue surrounding a sequestrate disc material produces enzymes that attract and activate macrophages. These enzymes are known as Monocyte Chemoattractant Protein-1(MCP-1)

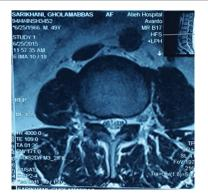

Figure 3: T2-weight MRI, axial view demonstrates the resorption of more than 90% of the disc material.

Page 3 of 4

and Interlukin-8 [32]. Later, interaction of these inflammatory macrophages and neovascularization around the disc leads to generation and secretion of new molecules of inflammatory cytokines mainly interlukin1, necessary for degrading the disc [33]. Released interlukine-1 around the disc fragment results in the production of tumor necrosis factor-a (TNF-a) [32]. On the other hand, it has been demonstrated that a degenerated disc itself, spontaneously produces high level of Matrix Metalo-Proteinases (MMPs) [34]. Such MMPs belong to the family of zinc-dependent proteases known to degrade cartilaginous tissues [34-37]. In fact, TNFa upregulates the expression of MMP1, MMP-3 and MMP-7 which already existed at the scene and newly produced ones [35,37,38]. The different types of these fortified MMP enzymes are a very potent proteoglycanase (proteinase) which can degrade the matrix of the disc tissue [34-37]. With their actions, the proteoglycan chains of the chondrocytes present in the disc material undergo autolysis with loss of their hydrophilic capacity, a process that is called chondrolysis [38]. This will ultimately result in desiccation of disc fragment and their gradual disappearance in an autocrine fashion [29,39]. The process of resolution is usually completed within 4 to 9 months after extrusion of a sequestrated disc material.

In these events, exposure of the disc material to systemic blood circulation within the rich vascular environment is the most significant independent determinant of spontaneous resolution [28,36,37,39]. Large disc fragments are more likely predicted to regress than small ones probably because of more exposure to inflammatory cells and extended neovascularized granulation tissue. In extraforaminal region, presence of capillaries, fat tissue and the surrounding connective network provide optimal situation for the enzymatic process necessary for spontaneous resolution. However not all far lateral disc herniation are sequestrated. Probably, in extraforaminal contained discs, dehydration and contraction of the annulus should be responsible in their size reduction.

Hopefully, with application of the contrasted MRI, one can easily differentiate between a sequestrated and contained disc. Since, neovascularization around the outer layer of the disc is exclusively seen in sequestrated ones, rim enhancement is only seen in the GD enhanced MRI of the former. Therefore, with demonstration of rim enhancement in MRI, within a month or two after appearance of radiculopathy, the responsible physician can assure the patient that spontaneous resolution will happen with high accuracy.

In conclusion, although severe and intractable pain in sequestrated extraforaminal disc herniation usually leads to surgical intervention, but conservative treatment with consideration of the possibility of spontaneous resolution of the offending disc might be thought and discussed to the patient as an alternative option. Extraforaminal injection of corticosteroids plus local aesthetics has positive effect on the amelioration process of pain intensity hence preparing the patient to accept conservative strategy. The sequestrated disc in the process of spontaneous resolution is liquefied which is shown as hyperintensity in T2-weighted MRI. Furthermore, ring enhancement demonstrated around the outer layer of the herniated disc in GD enhanced MRI is a strong clue that the disc is a sequestrated free fragment with high possibility of spontaneous resolution [40-42].

#### References

- Macnab I (1971) Negative disc exploration. An analysis of the causes of nerveroot involvement in sixty-eight patients. J Bone Joint Surg Am 53: 891-903.
- Abdullah AF, Ditto EW 3rd, Byrd EB, Williams R (1974) Extreme-lateral lumbar disc herniations. Clinical syndrome and special problems of diagnosis. J Neurosurg 41: 229-234.

- Patrick BS (1975) Extreme lateral ruptures of lumbar intervertebral discs. Surg Neurol 3: 301-304.
- 4. Postacchini F, Montanaro A (1979) Extreme lateral herniations of lumbar disks. Clin Orthop Relat Res 222-227.
- Jackson RP, Glah JJ (1987) Foraminal and extraforaminal lumbar disc herniation: diagnosis and treatment. Spine (Phila Pa 1976) 12: 577-585.
- Faust SE, Ducker TB, VanHassent JA (1992) Lateral lumbar disc herniations. J Spinal Disord 5: 97-103.
- Hood RS (1993) Far lateral lumbar disc herniations. Neurosurg Clin N Am 4: 117-124.
- Brown LJ (1987) Definitive diagnosis of extreme lateral lumbar disc herniation. Surg Neurol 27: 373-376.
- Moon KP, Suh KT, Lee JS (2009) Reliability of MRI findings for Symptomatic Extraforaminal Disc Herniation in Lumbar Spine. Asian Spine J 3: 16-20.
- Lee IS, Kim HJ, Lee JS, Moon TY, Jeon UB (2009) Extraforaminal with or without foraminal disk herniation: reliable MRI findings. AJR Am J Roentgenol 192: 1392-1396.
- Kim DG, Eun JP, Park JS (2012) New Diagnostic Tool for Far Lateral Lumbar Disc Herniation : The Clinical Usefulness of 3-Tesla Magnetic Resonance Myelography Comparing with the Discography CT. J Korean Neurosurg Soc 52: 103-106.
- Bakar B, Tekkok IH (2015) Far lateral disc herniation evaluated by coronal magnetic resonance imaging: case series. Turk Neurosurg 25: 132-136.
- Reulen HJ, Pfaundler S, Ebeling U (1987) The lateral microsurgical approach to the "extracanalicular" lumbar disc herniation. I: A technical note. Acta Neurochir (Wien) 84: 64-67.
- Abdullah AF, Wolber PG, Warfield JR, Gunadi IK (1988) Surgical management of extreme lateral lumbar disc herniations: review of 138 cases. Neurosurgery 22: 648-653.
- Donaldson WF 3rd, Star MJ, Thorne RP (1993) Surgical treatment for the far lateral herniated lumbar disc. Spine (Phila Pa 1976) 18: 1263-1267.
- Epstein NE1 (1995) Evaluation of varied surgical approaches used in the management of 170 far-lateral lumbar disc herniations: indications and results. J Neurosurg 83: 648-656.
- O'Brien MF, Peterson D, Crockard HA (1995) A posterolateral microsurgical approach to extreme-lateral lumbar disc herniation. J Neurosurg 83: 636-640.
- Epstein NE1 (1995) Different surgical approaches to far lateral lumbar disc herniations. J Spinal Disord 8: 383-394.
- O'Hara LJ, Marshall RW (1997) Far lateral lumbar disc herniation. The key to the intertransverse approach. J Bone Joint Surg Br 79: 943-947.
- Kambin P, Schaffer JL (1989) Percutaneous lumbar discectomy. Review of 100 patients and current practice. Clin Orthop Relat Res : 24-34.
- Lew SM, Mehalic TF, Fagone KL (2001) Transforaminal percutaneous endoscopic discectomy in the treatment of far-lateral and foraminal lumbar disc herniations. J Neurosurg 94: 216-220.
- Yeung AT, Tsou PM (2002) Posterolateral endoscopic excision for lumbar disc herniation: Surgical technique, outcome, and complication in 307 consecutive cases. Spine(Phila Pa 1976) 27: 722-731.
- Ahn Y, Lee SH, Park WM, Lee HY (2003) Posterolateral percutaneous endoscopic lumbar foraminotomy for L5-S1 foraminal or lateral exit zone stenosis. Technical note. J Neurosurg 99: 320-323.
- 24. Jang JS, An SH, Lee SH (2006) Transforaminal percutaneous endoscopic discectomy in the treatment of foraminal and extraforaminal lumbar disc herniations. J Spinal Disord Tech 19: 338-343.
- Porchet F, Chollet-Bornand A, de Tribolet N (1999) Long-term follow up of patients surgically treated by the far-lateral approach for foraminal and extraforaminal lumbar disc herniations. J Neurosurg 90: 59-66.
- Henmi T, Sairyo K, Nakano S, Kanematsu Y, Kajikawa T, et al. (2002) Natural history of extruded lumbar intervertebral disc hemiation. J Med Invest 49: 40-43.
- Gezici AR, Ergün R (2009) Spontaneous regression of a huge subligamentous extruded disc herniation: short report of an illustrative case. Acta Neurochir (Wien) 151: 1299-1300.

Page 4 of 4

- Hirabayashi S, Kumano K, Tsuiki T, Eguchi M, Ikeda S (1990) A dorsally displaced free fragment of lumbar disc herniation and its interesting histologic findings. A case report. Spine (Phila Pa 1976) 15: 1231-1233.
- Doita M, Kanatani T, Harada T, Mizuno K (1996) Immunohistologic study of the ruptured intervertebral disc of the lumbar spine. Spine (Phila Pa 1976) 21: 235-241.
- Koike Y, Uzuki M, Kokubun S, Sawai T (2003) Angiogenesis and inflammatory cell infiltration in lumbar disc herniation. Spine (Phila Pa 1976) 28: 1928-1933.
- Haro H, Shinomiya K, Komori H, Okawa A, Saito I, et al. (1996) Upregulated expression of chemokines in herniated nucleus pulposus resorption. Spine (Phila Pa 1976) 21: 1647-1652.
- 32. Yoshida M, Nakamura T, Sei A, Kikuchi T, Takagi K, et al.(2005) Intervertebral disc cells produce tumor necrosis factor alpha, interleukin-1beta, and monocyte chemoattractant protein-1 immediately after herniation: an experimental study using a new hernia model. Spine (Phila Pa 1976) 30(1): 55-61.
- 33. Kato T, Haro H, Komori H, Shinomiya K (2004) Sequential dynamics of inflammatory cytokine, angiogenesis inducing factor and matrix degrading enzymes during spontaneous resorption of the herniated disc. J Orthop Res 22(4): 895-900.
- Roberts S, Caterson B, Menage J, Evans EH, Jaffray DC, et al. (2000) Matrix metalloproteinases and aggrecanase: their role in disorders of the human intervertebral disc. Spine (Phila Pa 1976) 25: 3005-3013.
- 35. Weiler C, Nerlich AG, Zipperer J, Bachmeier BE, Boos N (2002) 2002 SSE Award Competition in Basic Science: expression of major matrix metalloproteinases

is associated with intervertebral disc degradation and resorption. Eur Spine J 11: 308-320.

- 36. Haro H, Komori H, Kato T, Hara Y, Tagawa M, et al. (2005) Experimental studies on the effects of recombinant human matrix metalloproteinases on herniated disc tissues--how to facilitate the natural resorption process of herniated discs. J Orthop Res 23: 412-419.
- Kanemoto M, Hukuda S, Komiya Y, Katsuura A, Nishioka J (1996) Immunohistochemical study of matrix metalloproteinase-3 and tissue inhibitor of metalloproteinase-1 human intervertebral discs. Spine (Phila Pa 1976) 21: 1-8.
- Takahashi H, Suguro T, Okazima Y, Motegi M, Okada Y, et al. (1996) Inflammatory cytokines in the herniated disc of the lumbar spine. Spine (Phila Pa 1976) 21: 218-224.
- Haro H, Crawford HC, Fingleton B, Shinomiya K, Spengler DM, et al. (2000) Matrix metalloproteinase-7-dependent release of tumor necrosis factor-alpha in a model of herniated disc resorption. J Clin Invest 105: 143-150.
- Komori H, Okawa A, Haro H, Muneta T, Yamamoto H, et al. (1998) Contrastenhanced magnetic resonance imaging in conservative management of lumbar disc herniation. Spine (Phila Pa 1976) 23: 67-73.
- 41. Yamashita K, Hiroshima K, Kurata A (1994) Gadolinium-DTPA--enhanced magnetic resonance imaging of a sequestered lumbar intervertebral disc and its correlation with pathologic findings. Spine (Phila Pa 1976) 19: 479-482.
- 42. Lohr M, Lebenheim L, Berg F, Stenzel W, Hescheler J, et al. (2014) Gadolinium enhancement in newly diagnosed patients with lumbar disc herniations are associated with inflammatory peridiscal tissue reactions - Evidence of fragment degradation?. Clinical Neurology and Neurosurgery 119: 28-34.