Bourezane and Bourezane, J Cosmo Trichol 2016,

DOI: 10.4172/2471-9323.1000109

Case Report Open Access

## Trichoscopy and Tinea Capitis: Comma and Corkscrew Hairs

Yazid Bourezane1\* and Yasmine Bourezane2

<sup>1</sup>Rue Alfred de Vigny, Besançon, France

<sup>2</sup>Rue Charles Flahault, Montpellier, France

\*Corresponding author: Yazid Bourezane, Faculty of Pharmacy, Rue Alfred de Vigny, Besançon, France, Tel: 642508692; Email: ybourezane@free.fr

Received date: May 2, 2016; Accepted date: May 16, 2016; Published date: May 25, 2016

Copyright: © 2016, Bourezane Y, et al. This is an open-access article distributed under the terms of the Creative Commons Attribution License, which permits unrestricted use, distribution and reproduction in any medium, provided the original author and source are credited.

## Case Study

This dermoscopic image is from a non-scarring alopecia in a 6 years female African Child that started 2 months ago.

What is your diagnosis?

- 1. Alopecia areata?
- 2. Tinea capitis?
- 3. Trichotillomania?
- 4. Androgenic alopecia?
- 5. Lichen planopilaris?

This 6 years old female child, from Mayotte, presented a diffuse parietal alopecia with scaling since 2 months (Figure 1). Dermoscopic of hair scalp (Trichoscopy) shows comma hairs (Figure 2, circles) and corkscrew hair (Figure 2, squares) suggesting the diagnosis of Tinea Capitis (TC). Mycological cultures identified *Trichophyton tonsurans* infection. Treatment with griseofulvine leads to complete clinical (Figure 3) and dermoscopic (Figure 4) resolution of alopecia.

Comma-shaped hairs first reported by Slowinska [1] appeared to be a marker of TC and may represent an intermediate stage in evolution of TC before formation of dystrophic hairs. They were characterized by a sharp slanting end, homogeneous thickness, and pigmentation of the hair shaft. Corkscrew hair described by Hugues [2] showed more exaggerated coiled appearance of the hair shaft.

Trichoscopy is helpful in diagnosing various hair and scalp diseases [3] mainly *Androgenic alopecia* (Anisotrichia), *Alopecia areata* (Yellow and black dots, Exclamation Mark Hair), *Lichen planopilaris* (Perifollicular scalling, White dots and Perifollicular inflammation), *Trichotillomania* (curled and/or tulip hairs).

## **Figures**

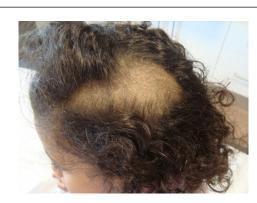

Figure 1: Non cicatricial and extensive alopecia.

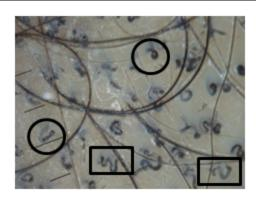

Figure 2: Comma Hair (Circles), Corkscrew Hair (Squares).

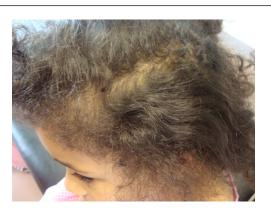

Figure 3: Clinical resolution of alopecia after two months treatment.



Figure 4: Normalization of trichoscopy after two months of treatment.

## References

- Slowinska M, Rudnicka L, Schwartz RA, Kowalska OE, Rakowska A, et al. (2008) Comma Hairs: a dermatoscopic marker for tinea capitis: A rapid diagnostic method. J Am Acad Dermatol 59: S77-S79.
- Hugues R, Chiaverini C, Bahadoran P, Lacour JP (2011) Corkscrew Hair: A New Dermoscopic Sign for Diagnosis of Tinea Capitis in Black Children. Arch Dermatol 147: 355-356.
- 3. Tosti A (2011) Trichoscopy in clinical care. Arch Dermatol 147: 356.