

Clinical Image of Malocclusion Case

Amal H Abuaffan*

Department of Orthodontics, Pedodontics and Preventive Dentistry, University of Khartoum, Sudan

*Corresponding author: Abuaffan AH, Associate professor, head department of Orthodontics, Pedodontics and Preventive Dentistry, Faculty of Dentistry, University of Khartoum, B O Box 1719 Khartoum, Sudan, Tel: 00249-912696035; E-mail: amalabuaffan@yahoo.com

Received date: April 28, 2016; Accepted date: April 29, 2016; Published date: April 30, 2016

Copyright: © 2016 Abuaffan AH. This is an open-access article distributed under the terms of the Creative Commons Attribution License, which permits unrestricted use, distribution, and reproduction in any medium, provided the original author and source are credited.

Malocclusion Case



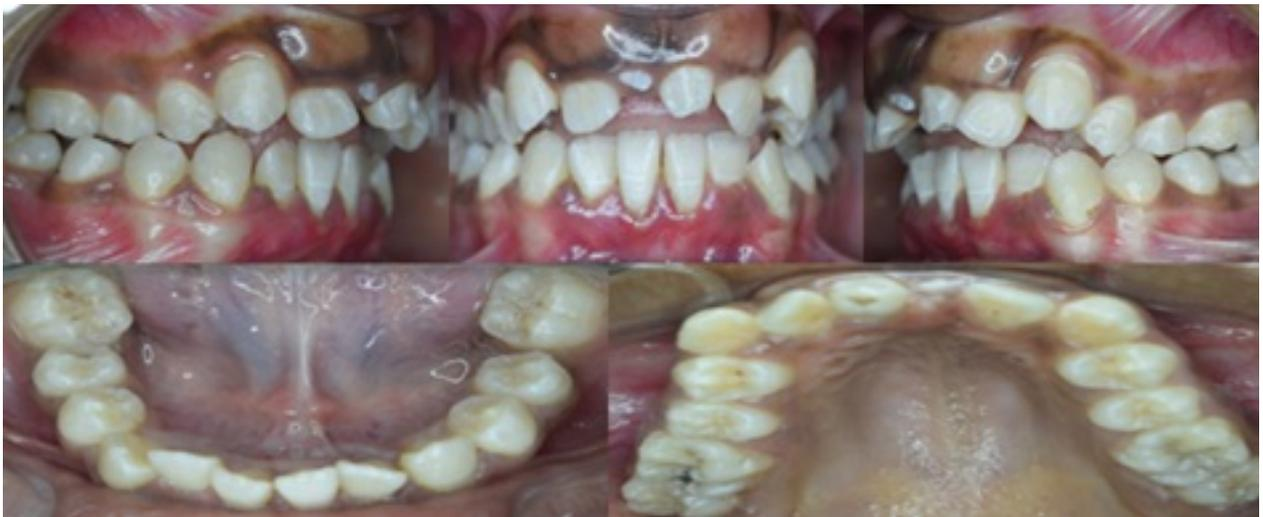

Figure 1: Intra oral view.



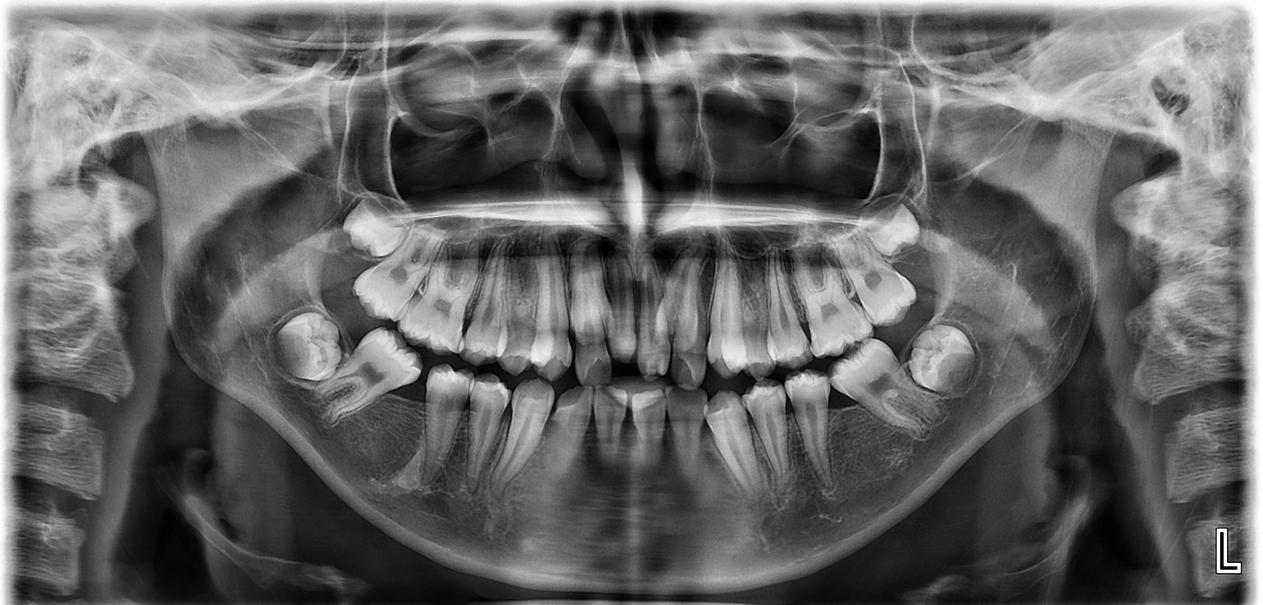

Figure 2: Orthopantomogram view.

Young girls 14 year old presented with:

Angle CI: II malocclusion.

Un erupted upper permanent incisors.

Erupted two supernumerary teeth on the region of permanent central incisors.

Anterior open bite (Figures 1 and 2).