

Clinical Image of Tinea corporis

Metri K

Ayurveda and Yoga therapy consultant, S-VYASA University, Bangalore, India

***Corresponding author:** Kashinath G Metri, Ayurveda and Yoga therapy consultant, S-VYASA University, Bangalore, India, Tel: 9035257626; E-mail: kgmhetre@gmail.com

Rec date: Nov 3, 2014, **Acc date:** Nov 12, 2014, **Pub date:** Nov 15, 2014

Copyright: © 2014 Metri K. This is an open-access article distributed under the terms of the Creative Commons Attribution License, which permits unrestricted use, distribution, and reproduction in any medium, provided the original author and source are credited.

Clinical Image

This patient is having red color lesion on his anterior and posterior aspect of the thigh along with itching since one and half year. It is a case of tinea corporis.



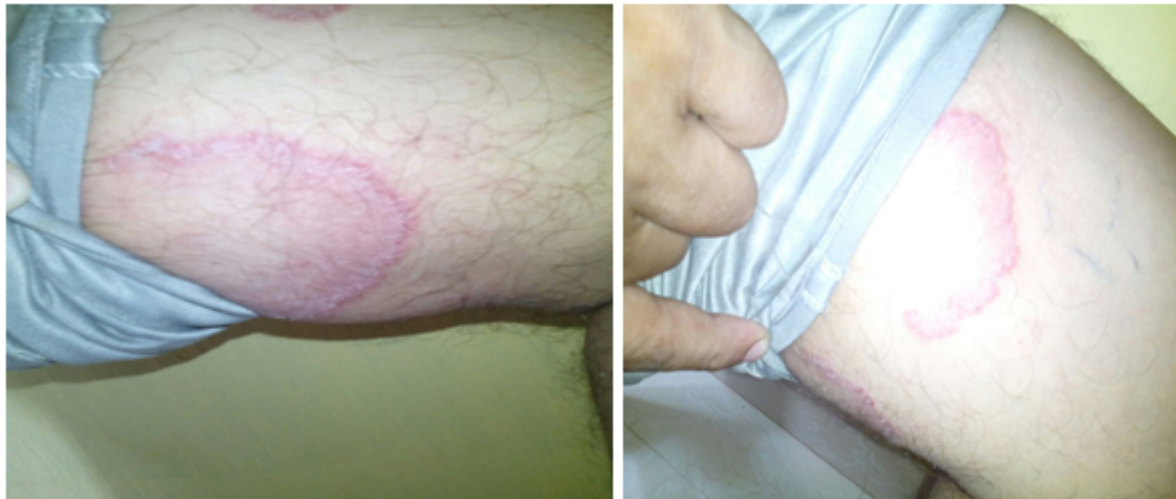

Figure 1: Patient is having red color lesion on his anterior and posterior aspect of the thigh.

Tinea corporis is very common fungal infections seen in both general practitioners and dermatologists. Usually associated with itching and lesion which generally subside by antifungal therapy.