Image Article Open Access

Image of Spinal Cord Utilitarian Magnetic Resonance Imaging (fMRI)

John Mackle*

Department of Health and Science, Mizan - Tepi University, Somalia

Image Article

Practical attractive reverberation of the spinal string (spinal fMRI) is a transformation of the fMRI technique that has been created for use in the mind. Albeit the fundamental standards basic the techniques are something similar, spinal fMRI requires various explicit transformations to oblige the intermittent movement of the spinal string, the little cross-sectional measurements (around 8 mm x 15 mm at the biggest area), the length (~45 cm in grown-up people), and the way that the attractive field that is utilized for MRI shifts with position in the spinal rope on account of attractive helplessness contrasts among bone and tissues. Spinal fMRI has been utilized to deliver guides of neuronal movement at most levels of the spinal rope in light of different improvements, like touch, vibration, and warm changes, and with engine assignments [1].

What Does the Child Do during an fMRI?

The fMRI is done utilizing a specific MRI scanner. The youngster lies on the scanner bed, a head loop is set over the head and delicate cushions are set up to assist with standing firm on their head in the right situation. Once in a while earphones and little mirrors are utilized to assist with introducing the various exercises. The kid should lie exceptionally still the whole length of the sweep which, can endure somewhere in the range of 30 minutes to 60 minutes. During the filtering, the youngster is given different errands to perform, like tapping fingers, paying attention to stories or considering words. Each undertaking regularly goes on around five minutes

Cerebrum filters alone can't be utilized to analyse a psychological issue, like chemical imbalance, tension, discouragement, schizophrenia, or bipolar problem. At times, a mind output may be utilized to preclude other clinical sicknesses, like a growth, that could cause side effects like a psychological problem, like sorrow.

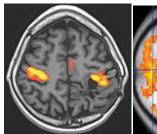

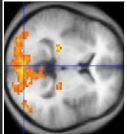

Figure 1: Utilitarian Magnetic Resonance Imaging (fMRI).

Subjects in the review lay in a high level MRI machine with a field of view adequately long to catch pictures from the mind and, simultaneously, from the cervical spinal line, where signs to and from the hand muscles go back and forth. Subjects performed two finger-tapping undertakings, one straightforward (tapping the fourth, third, second, and first fingers in progression) and one complex (tapping the fourth, first, third, second and fourth fingers). The speed with which they enhanced each errand was recorded, just as the progressions in blood oxygen level-subordinate (BOLD) signal from different districts in the cerebrum and spinal rope as they took in the assignment [2].

Clinical use

As a general rule, fMRI assists us with distinguishing dynamic spaces of the cerebrum that are significant for playing out a specific capacity. Normal spaces of interest are ordinarily in the left worldly and front facing flaps for discourse and language, two-sided occipital projections for vision and reciprocal engine cortex for developments.

In case neurosurgery is needed to eliminate an injury in the cerebrum causing wild seizures or to eliminate a mind growth, one objective is to stay away from or limit expulsion of cerebrum tissue imperative to the capacities depicted previously. FMRI can be a helpful non-obtrusive technique to distinguish significant useful regions preceding a medical procedure.

References

- R. M. W. Dixon R. M. W. Dixon 2017 in Oxford Scholarship Online, What Dyirbal uses instead of commands.
- 2. Andrei Holodny, 2008 Bob Hou, Physical Principles of BOLD fMRI-What Is Important for the Clinician Functional Neuroimaging on pages 1-12.

*Corresponding author: John mackle, Department of Health and Science, Mizan - Tepi University, Somalia, E-mail: johnmakle01@ui.da

Recieved October 19, 2021; Accepted October 24, 2021; Published October 31, 2021

Citation: Mackle J (2021) Image of Spinal Cord Utilitarian Magnetic Resonance Imaging (fMRI). OMICS J Radiol 10: 347.

Copyright: © 2021 Mackle J. This is an open-access article distributed under the terms of the Creative Commons Attribution License, which permits unrestricted use, distribution, and reproduction in any medium, provided the original author and source are credited.