

45 Years Old Male Patient with Malignant Melanoma of the Lower Lip

Mohammed Hamood AlSaeedi*

Kuwait University Hospital, Sanaa, Yemen



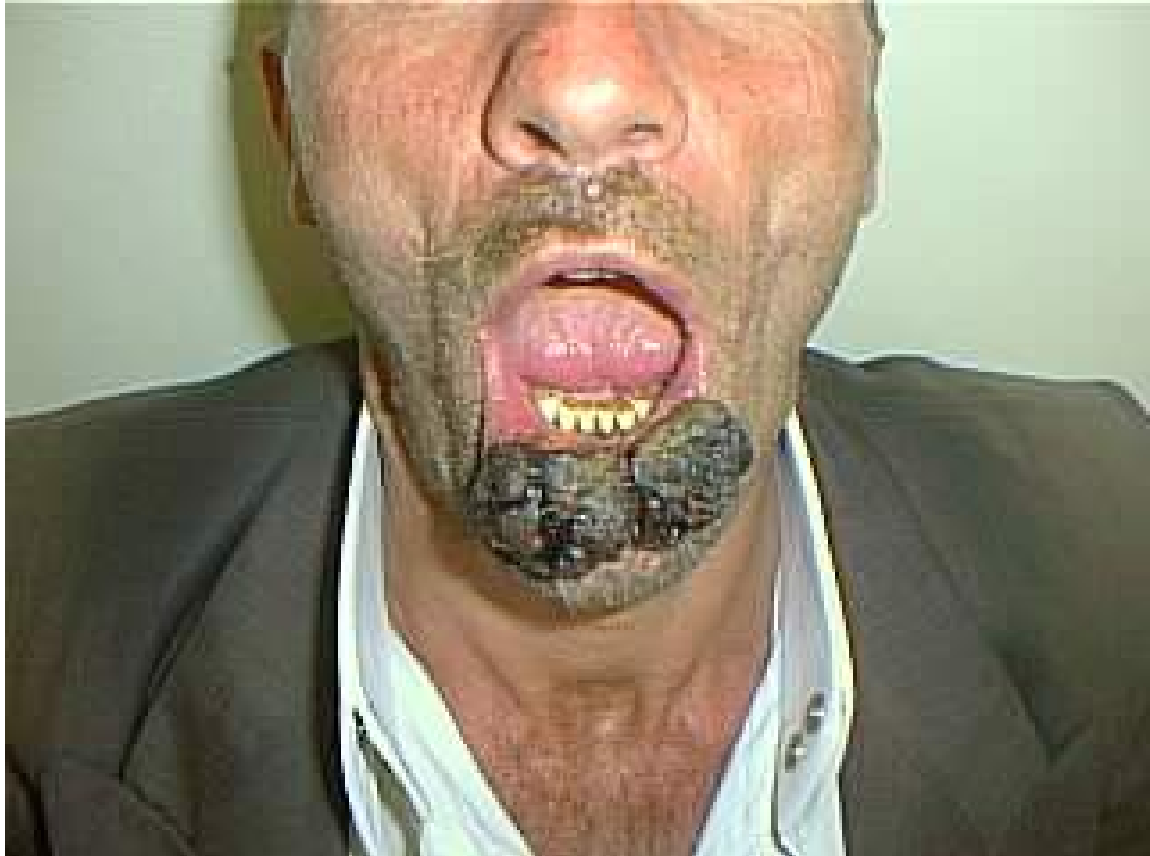

Figure 1: 45 Years Old Male Patient with Malignant Melanoma of the Lower Lip

45 years old male patient with malignant melanoma in the lower lip, the mass start as a small mass in the center of lower lip and growing rapidly, with itching and pain. Patient is heavy smoker since more than 25 years ago (Figure 1).

*Corresponding author: Mohammed Hamood AlSaeedi, Head of Plastic and Reconstructive Surgery Kuwait University Hospital, Alsetin Street, Sanaa 303, Yemen, Tel: 967777759909; Fax: 00967381156; E-mail: alsaeedi29@yahoo.com

Received: November 15, 2014; **Accepted:** November 18, 2014; **Published:** November 20, 2014

Citation: AlSaeedi MH (2014) 45 Years Old Male Patient with Malignant Melanoma of the Lower Lip. *Pigmentary Disorders* 1:i102. doi: [10.4172/2376-0427.1000i02](https://doi.org/10.4172/2376-0427.1000i02)

Copyright: © 2014 AlSaeedi MH. The terms of the Creative Commons Attribution License, which permits unrestricted use, distribution, and reproduction in any medium, provided the original author and source are credited.